R T D C B

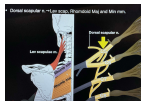

Dorsal Scapular "C_5"

Supra scapular n.

C_5

C_6

C_7

C_8

T_1

Pectoralis major muscle

Lateral Pectoral n.

Lateral Cord

A1

P1

Suprclavian n.

Upper Trunk ①

Suprclavius muscle

Latissimus dorsi muscle

Subscapularis

Thoraco dorsal n.

Upper/lower subscapular n.

A2

A

R

M

Posterior Cord

Teres major muscle

Middle Trunk ②

P2

ملقط للذاكرة

SALT

Long Thoracic n.

Serratus Anterior muscle

Lateral root of Median nerve

M

Median

U

P3

Pectoralis muscles major minor

medial cutaneous n. forearm arm

Medial Pectoral n.

A3

Medial Cord

lower Trunk ③

Lateral Pectoral nerve

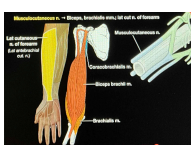

Musculocutaneous n.

M

A → Axillary n.

R → Radial n.

M

U

Brandes

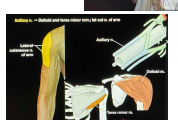

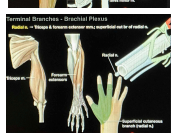

Median n. →

Ulnar n. →

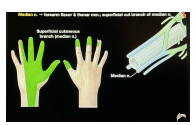

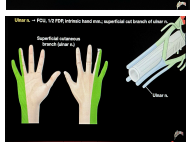

{Note: Radial nerve is the largest Branch and supplies all extensor muscles of the Hand and forearm.