Histology Gastrointestinal Tract

Done by Joud Al-Zubaidi

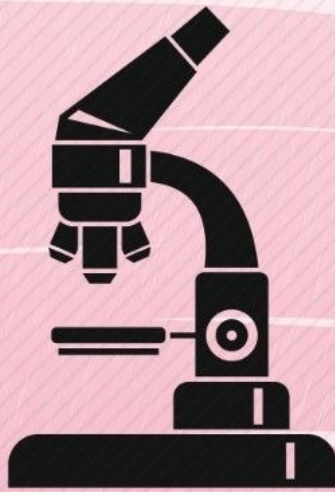

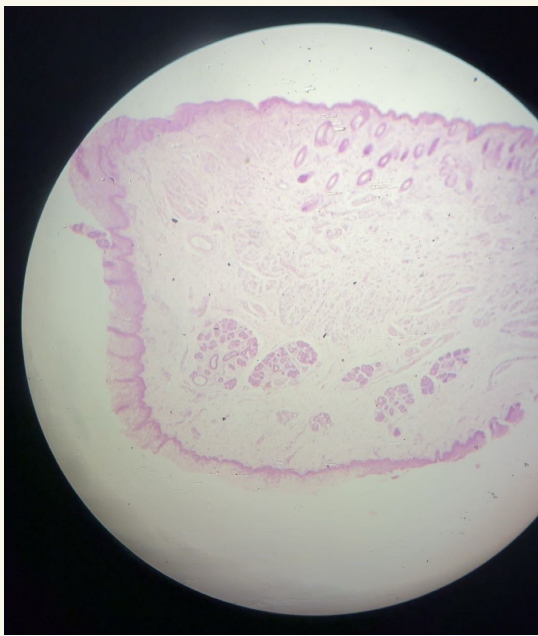

Lipe



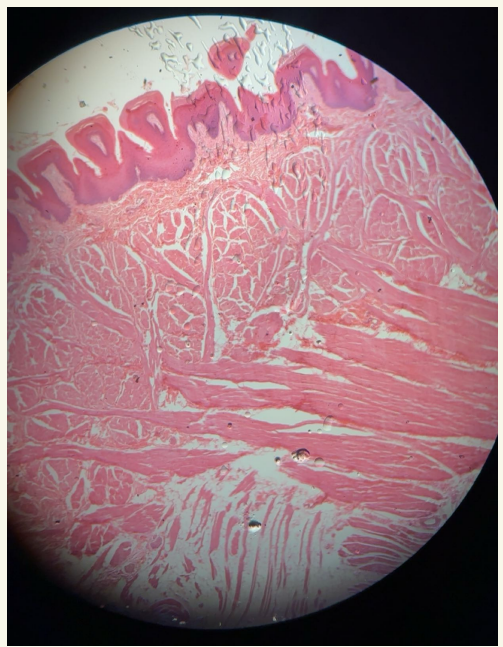

Tongue



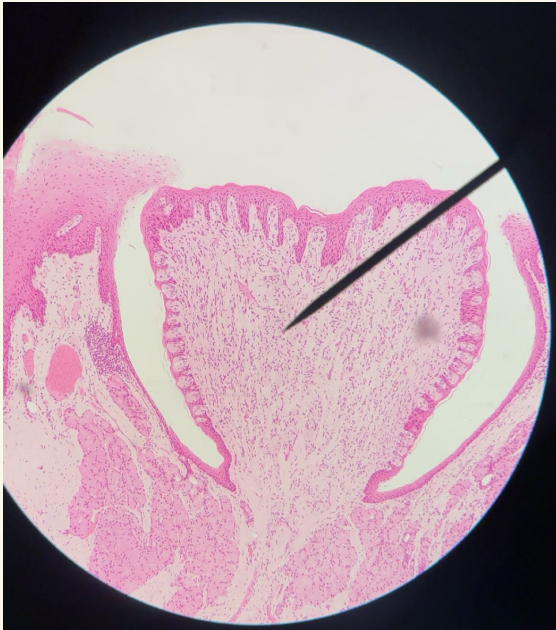

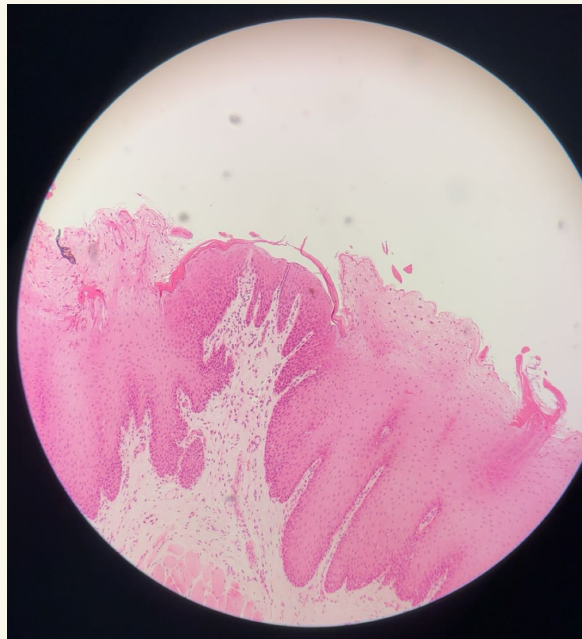

Circumvallate papillae [tongue] Fungiform papillae [tongue]



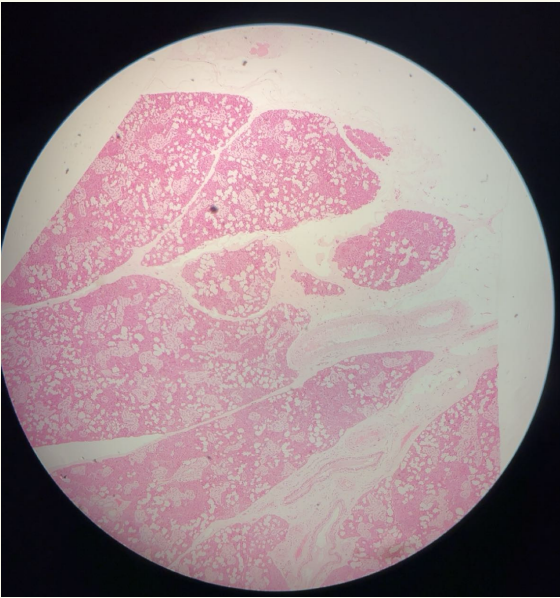

Submandibular gland



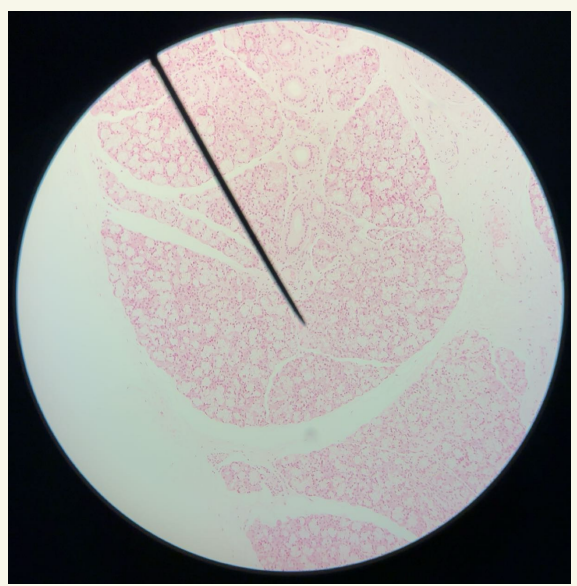

Sublingual gland



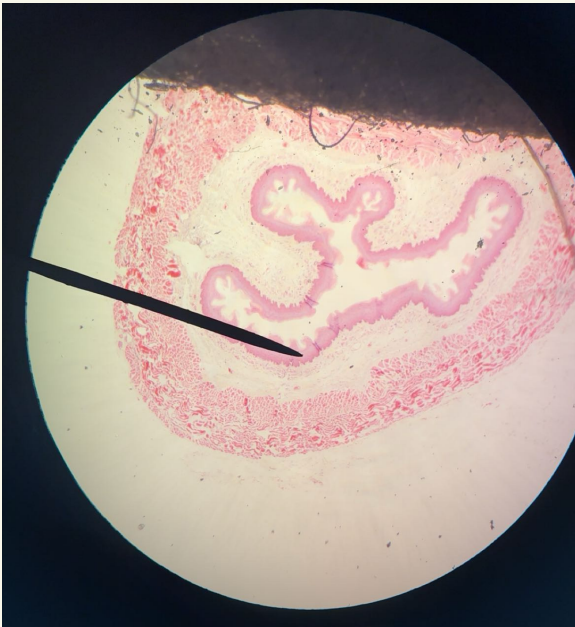

***Esophagus upper part +
Trachea***



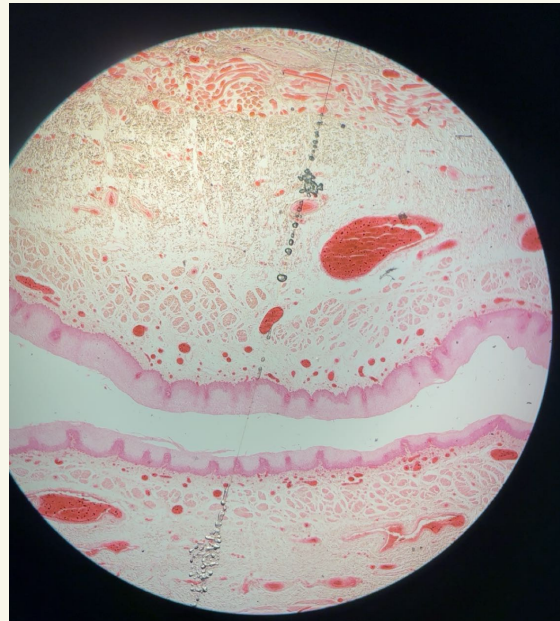

Esophagus middle third



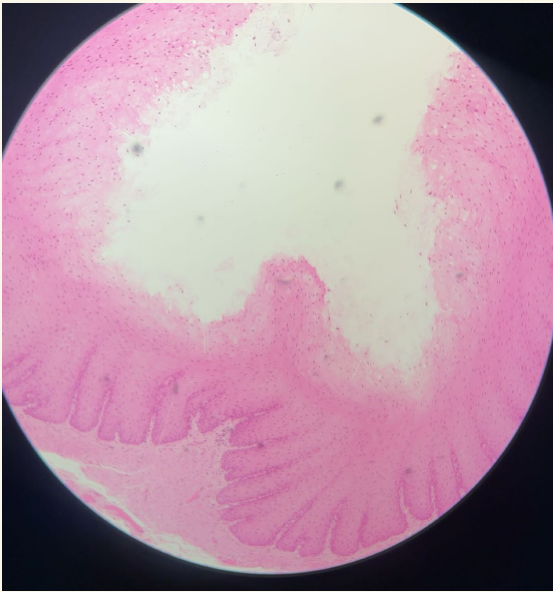

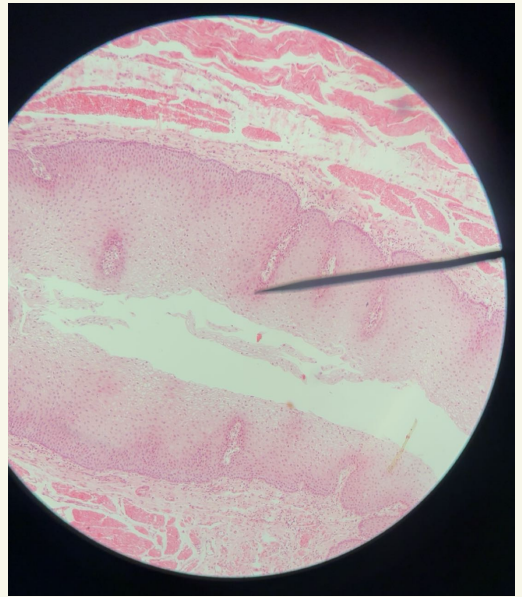

Esophagus lower third

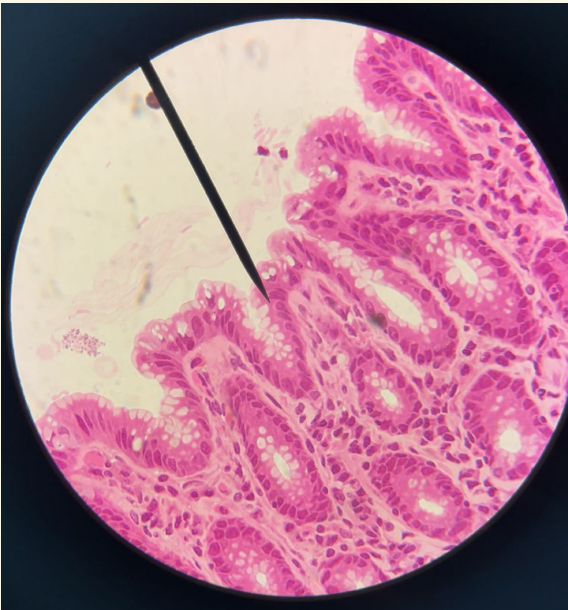

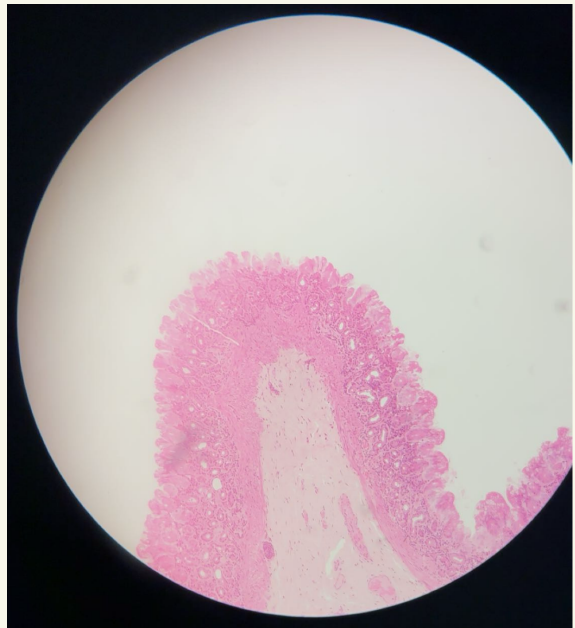

Stomach pylorus

Stomach cardiac region



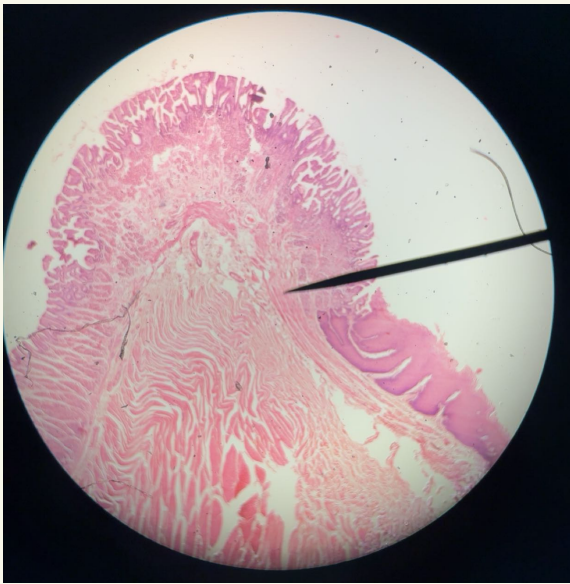

Stomach [cardia]
Esophago gastric Junction



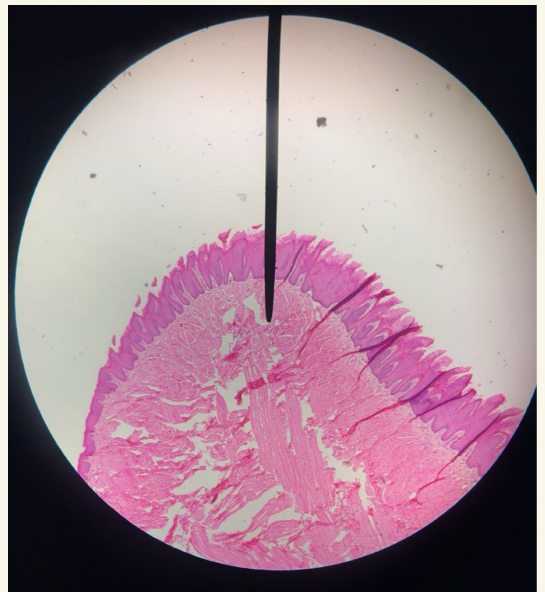

Tongue



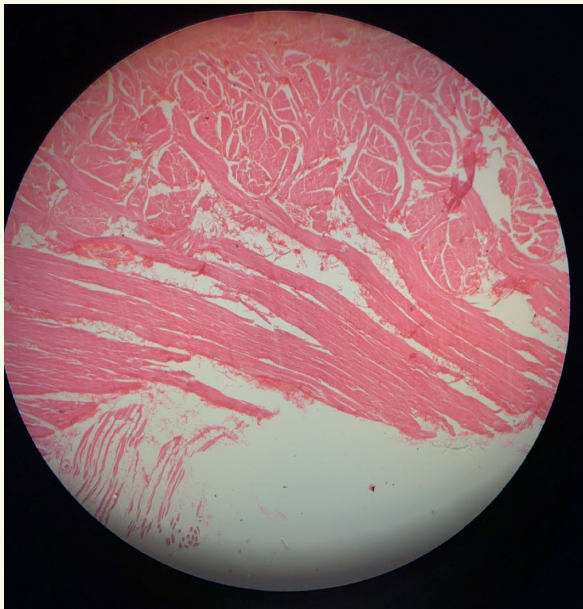

Tongue



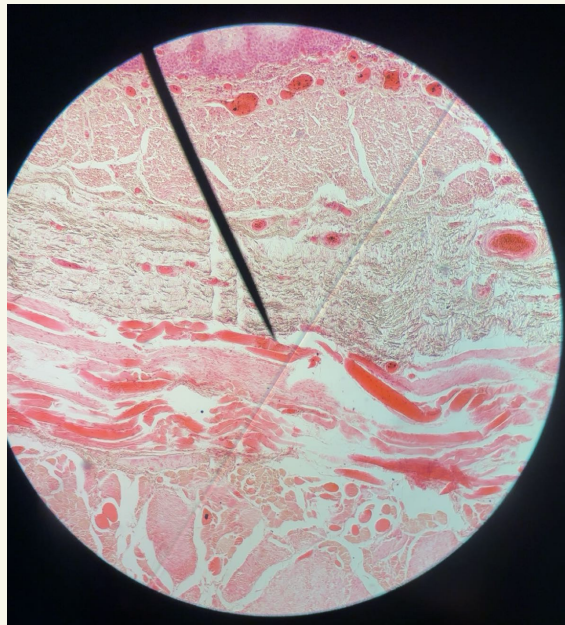

Esophagus middle third



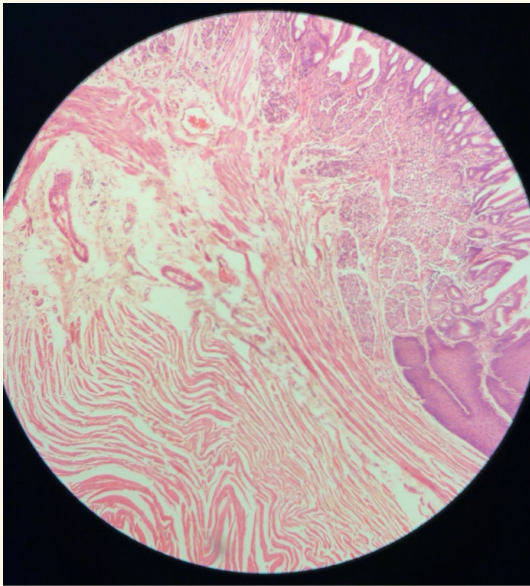

***Stomach [cardia]
Esophago gastric Junction***



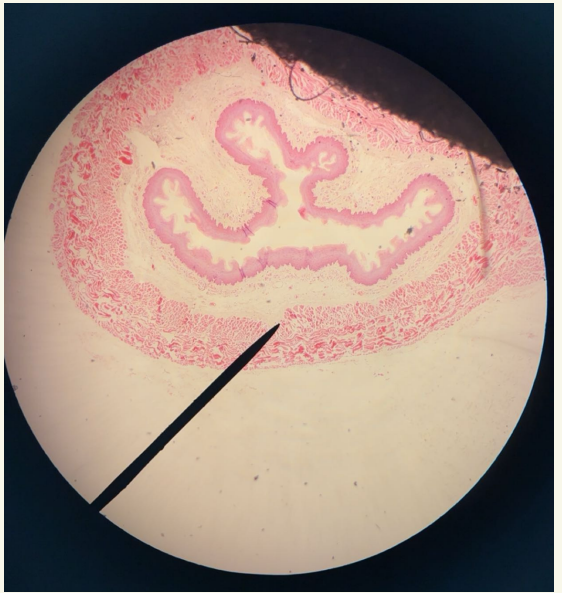

***Esophagus upper part +
Trachea***



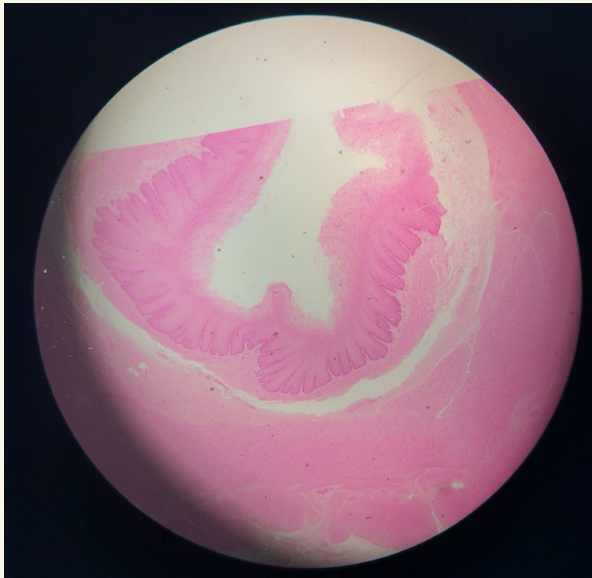

Esophagus lower third



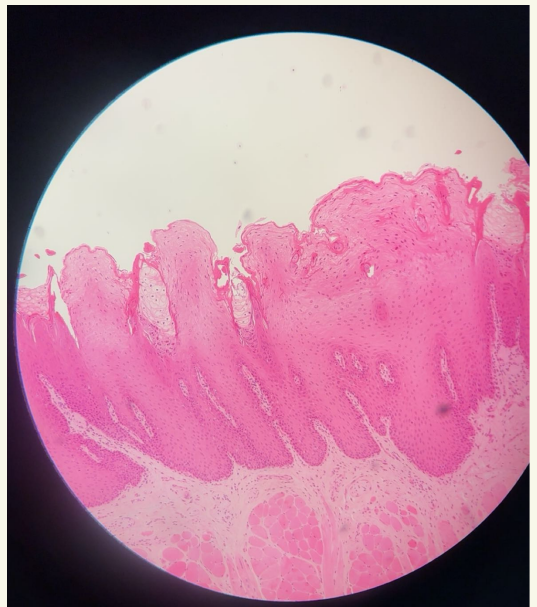

Filiform papilla [tongue]



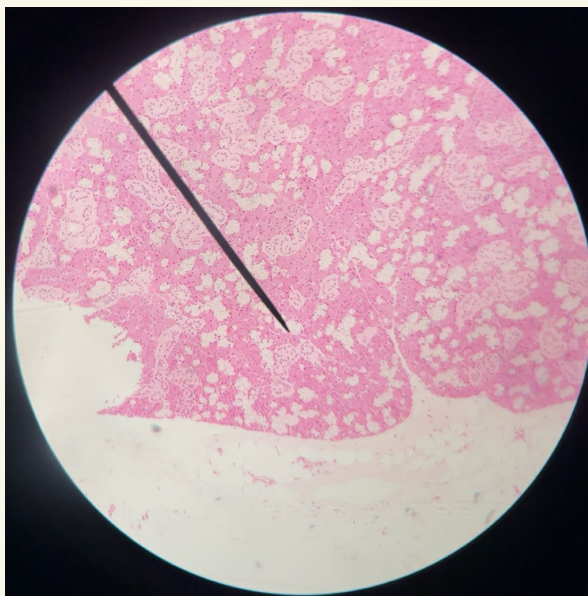

Submandibular gland



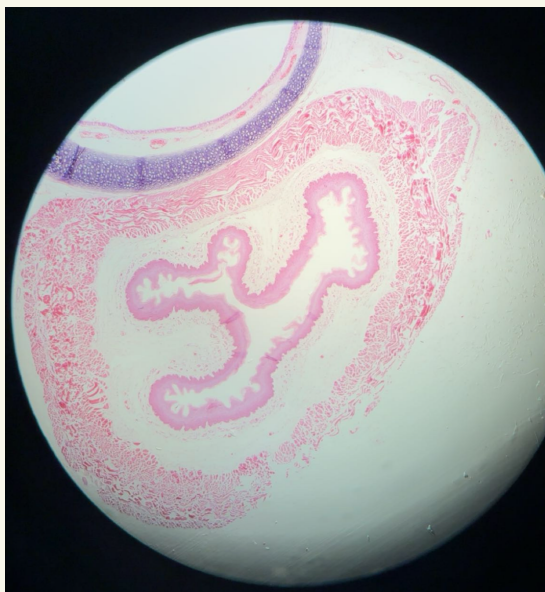

***Esophagus upper part +
Trachea***



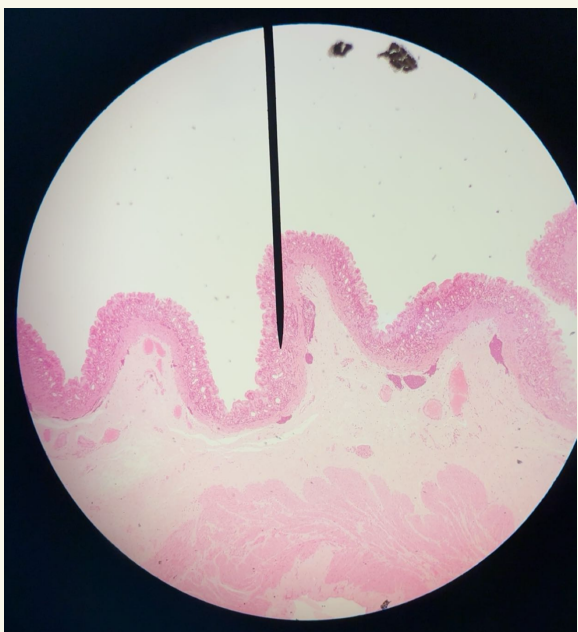

Stomach cardia



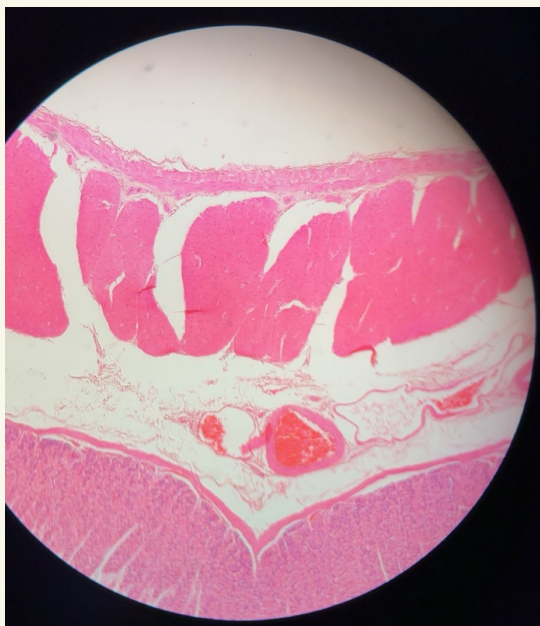

Stomach fundus