ربّ اشرح لي صدري ويسّر لي أمري واحلل عقدة من لساني يفقه قلبي.
اللهم ارزقني فهم النبيين وحفظ المرسلين والهام الملائكة المقربين.

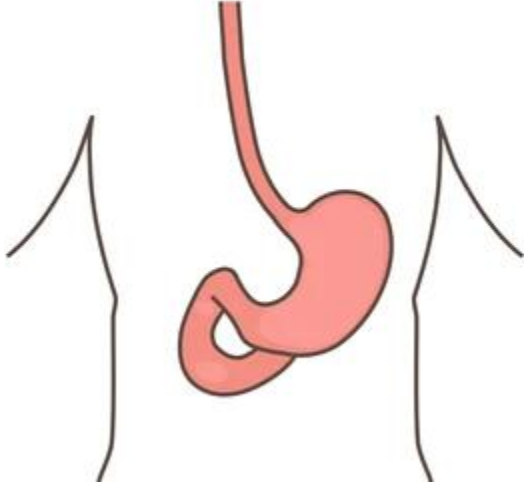

Histology Lab Pictures

I included all the sample pictures except
the “sublingual gland” sample picture ☹

Good luck!





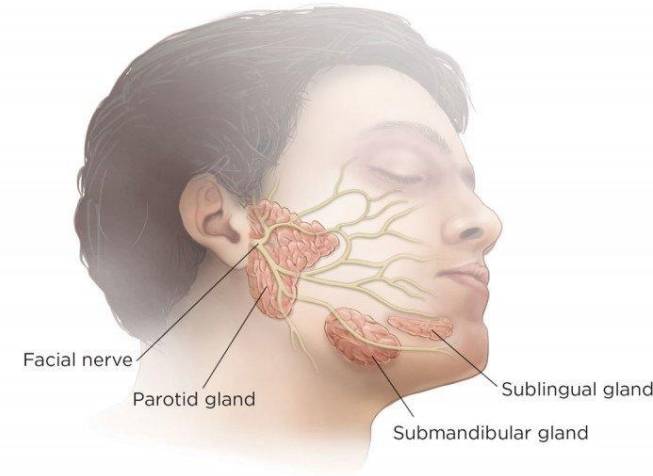

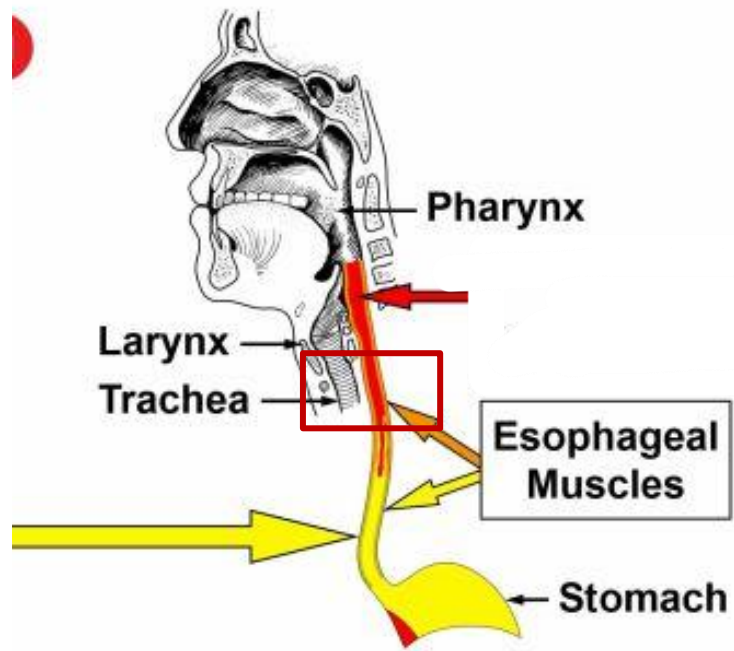

Esophagus – Upper Third + Trachea



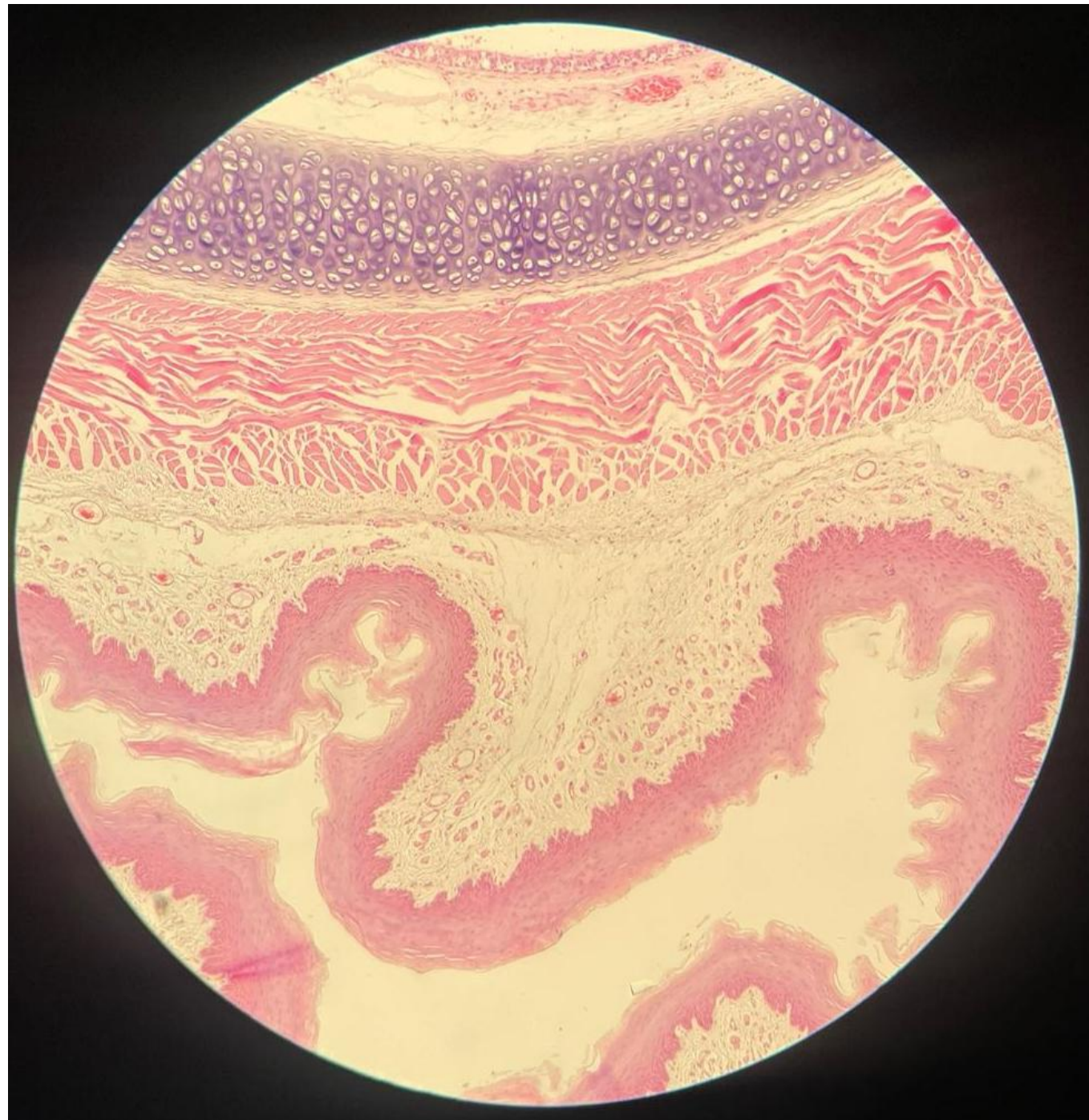

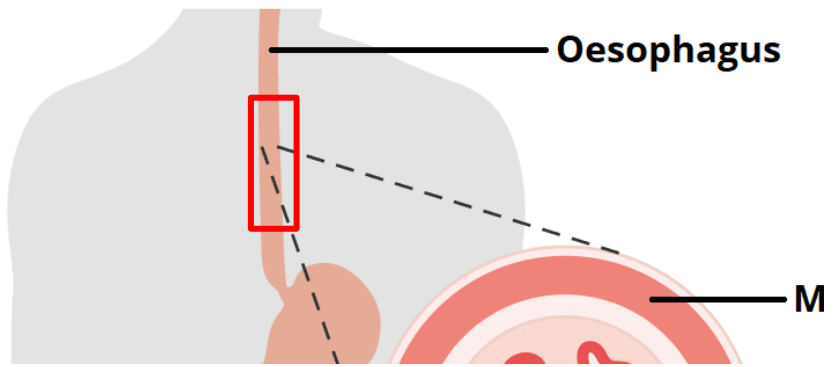

Esophagus – Middle Third





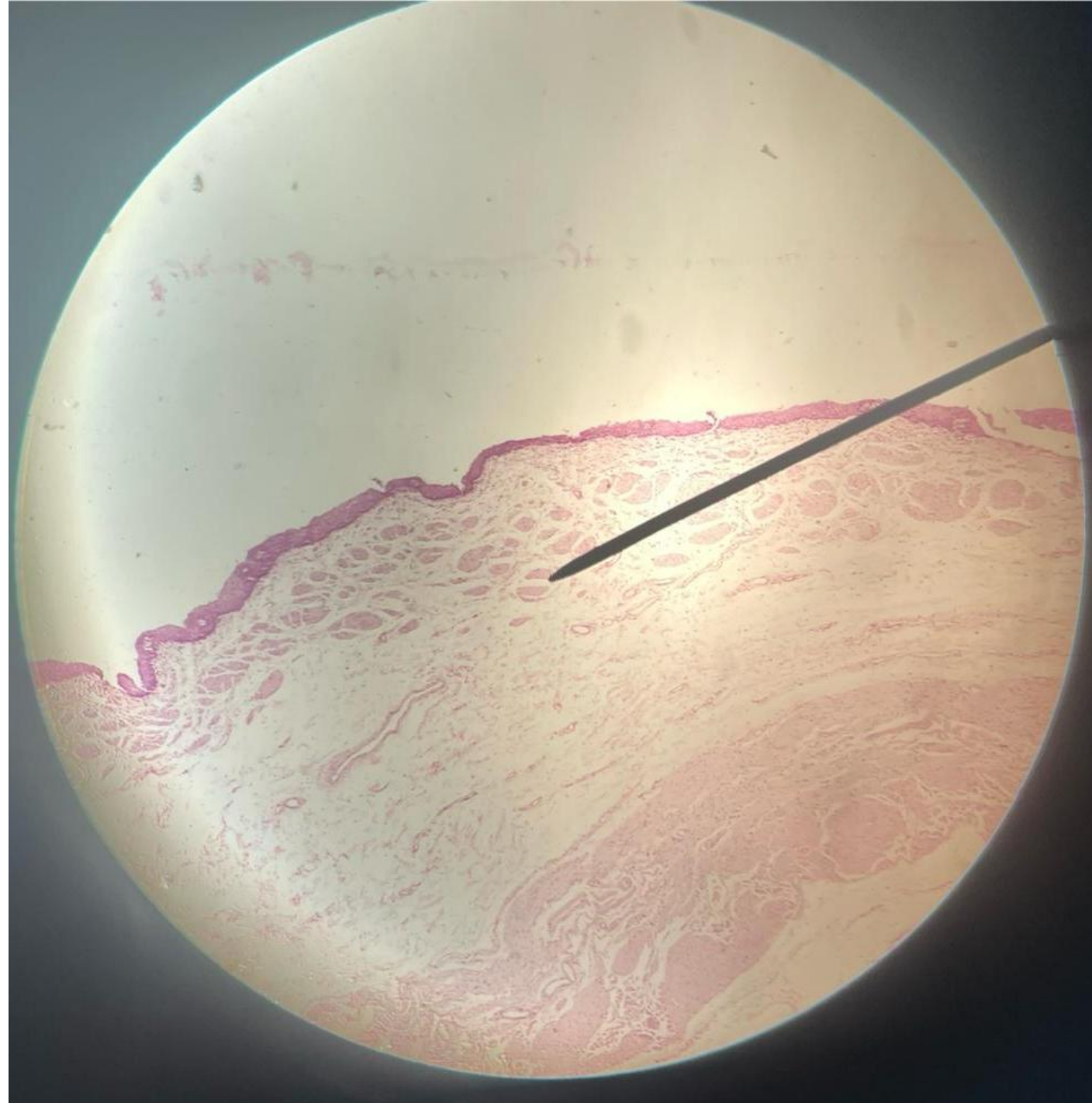

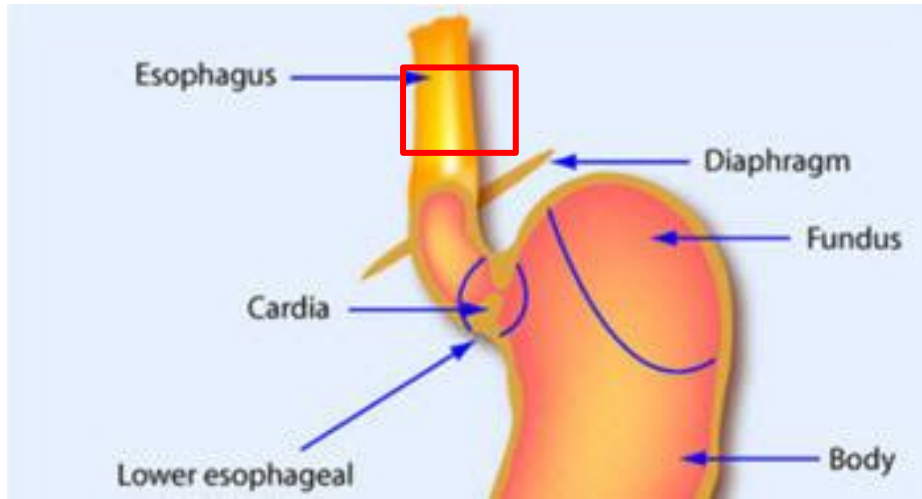

Esophagus – Lower Third

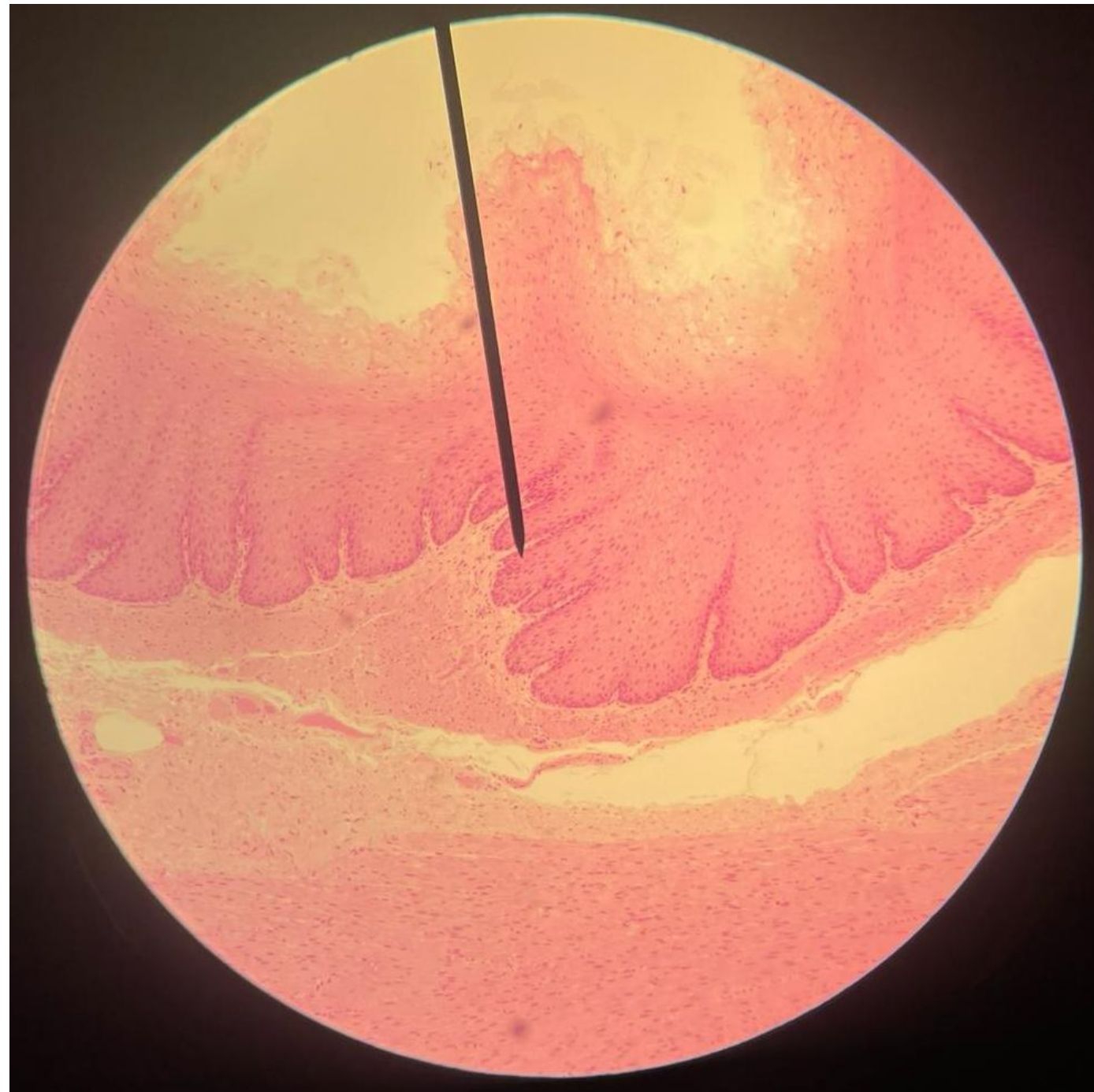

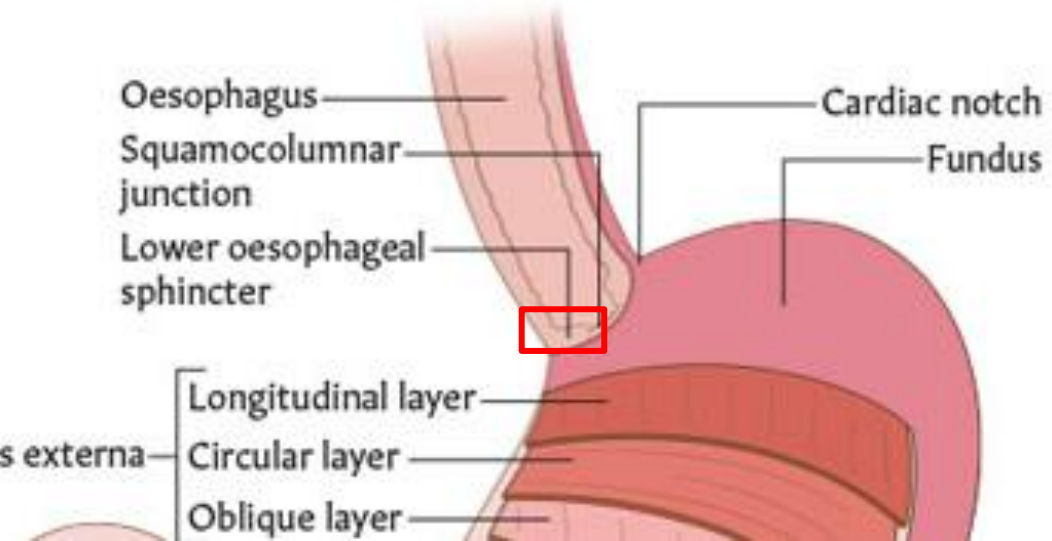

Esophagus – Lower Third (LES)

LES: Lower Esophageal Sphincter

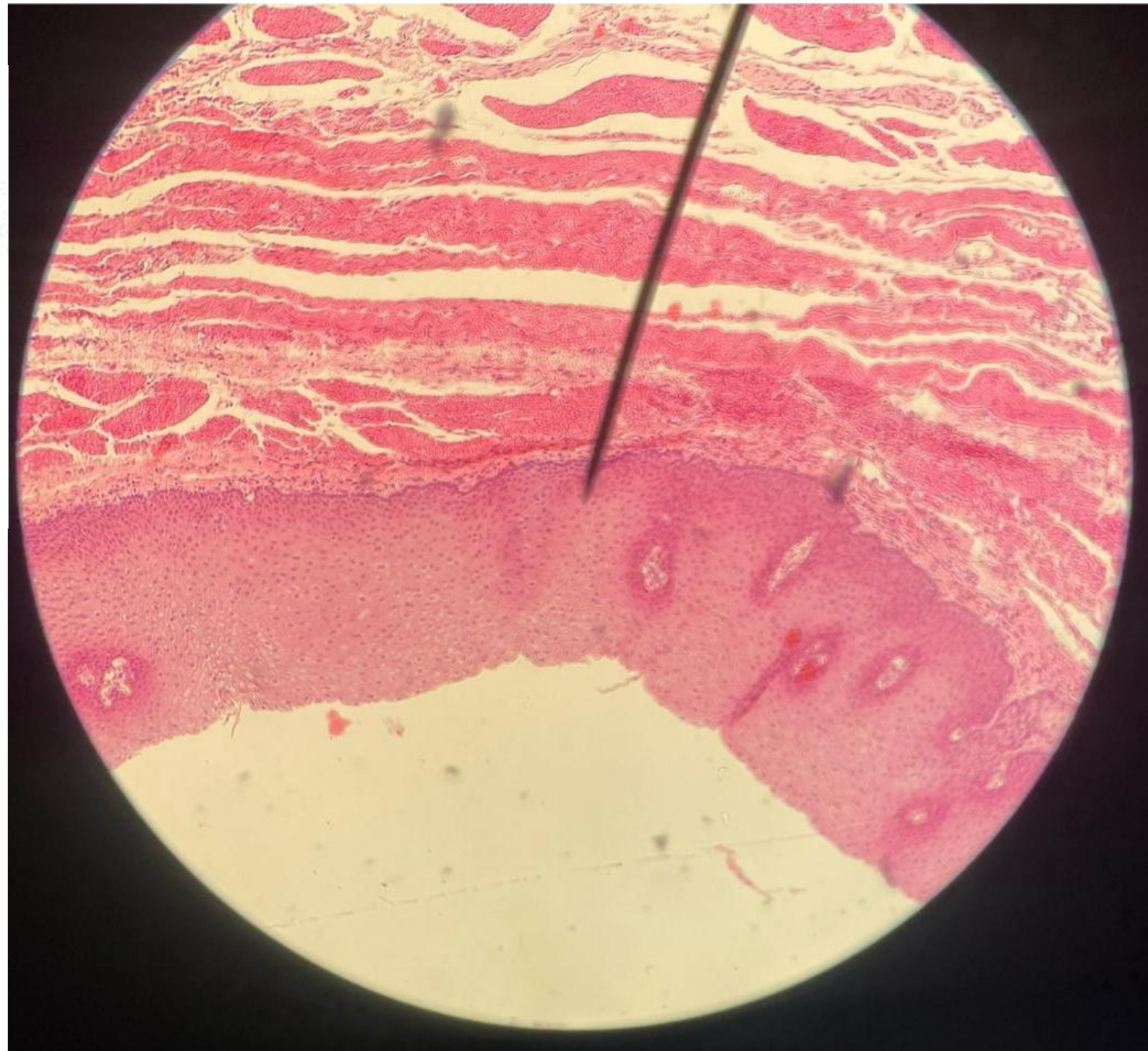

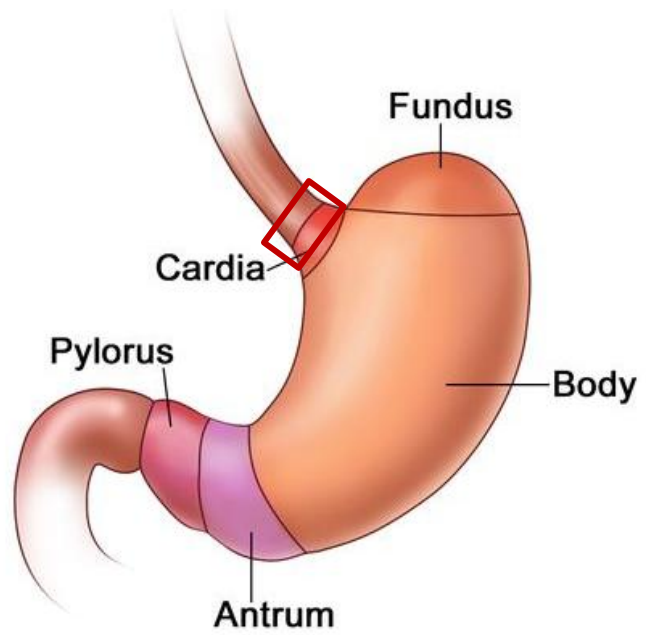

Stomach – Cardia (Esophagogastric Junction)

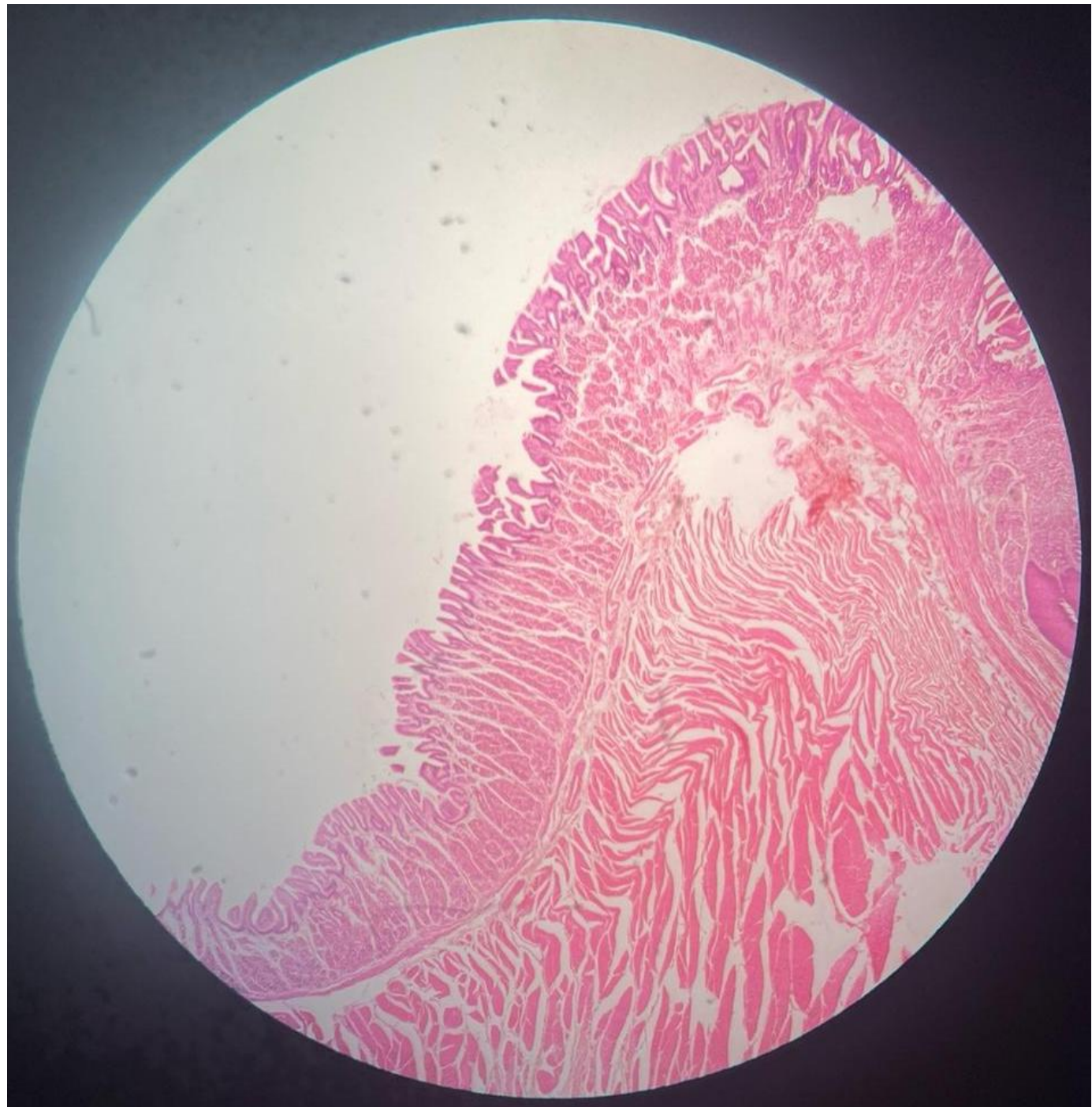

Sections of the Stomach

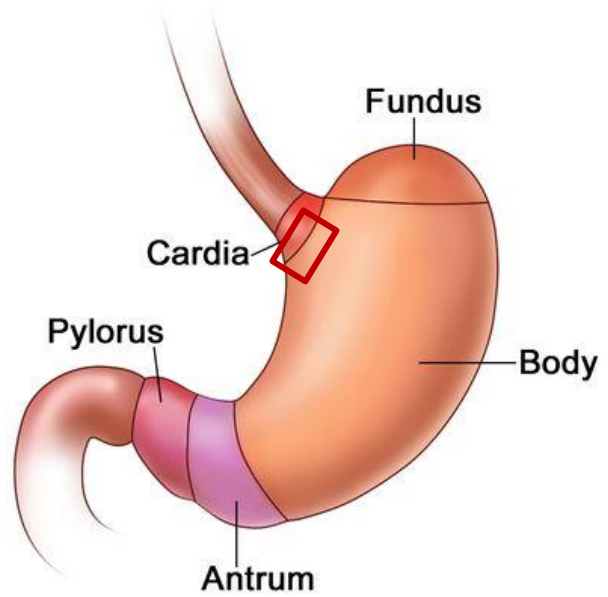

© 2018 Terese Winslow LLC
U.S. Govt. has certain rights

Stomach - Cardia



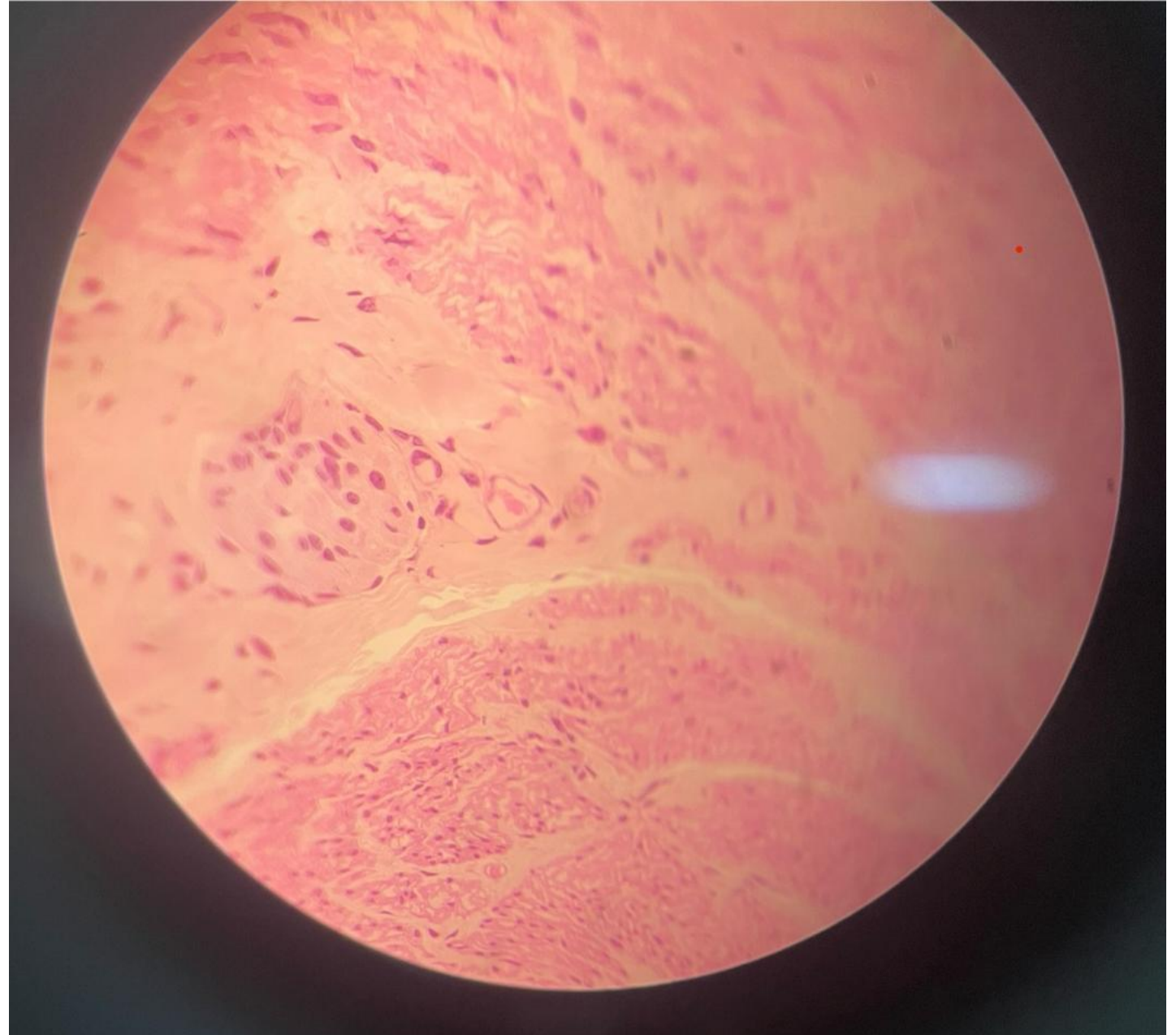

Sections of the Stomach

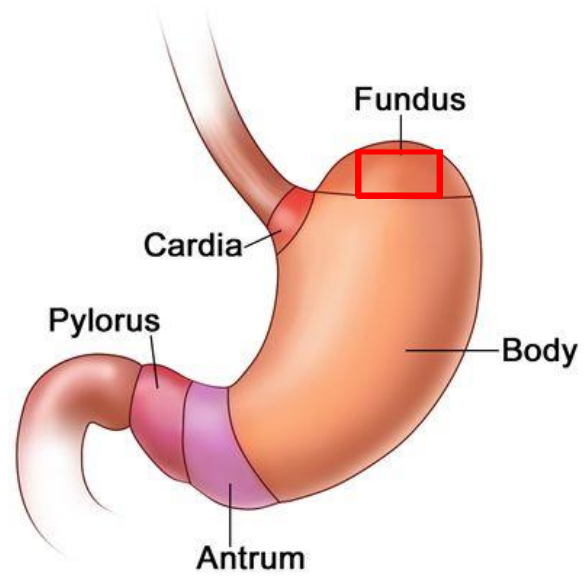

© 2018 Terese Winslow LLC
U.S. Govt. has certain rights

Stomach - Fundus

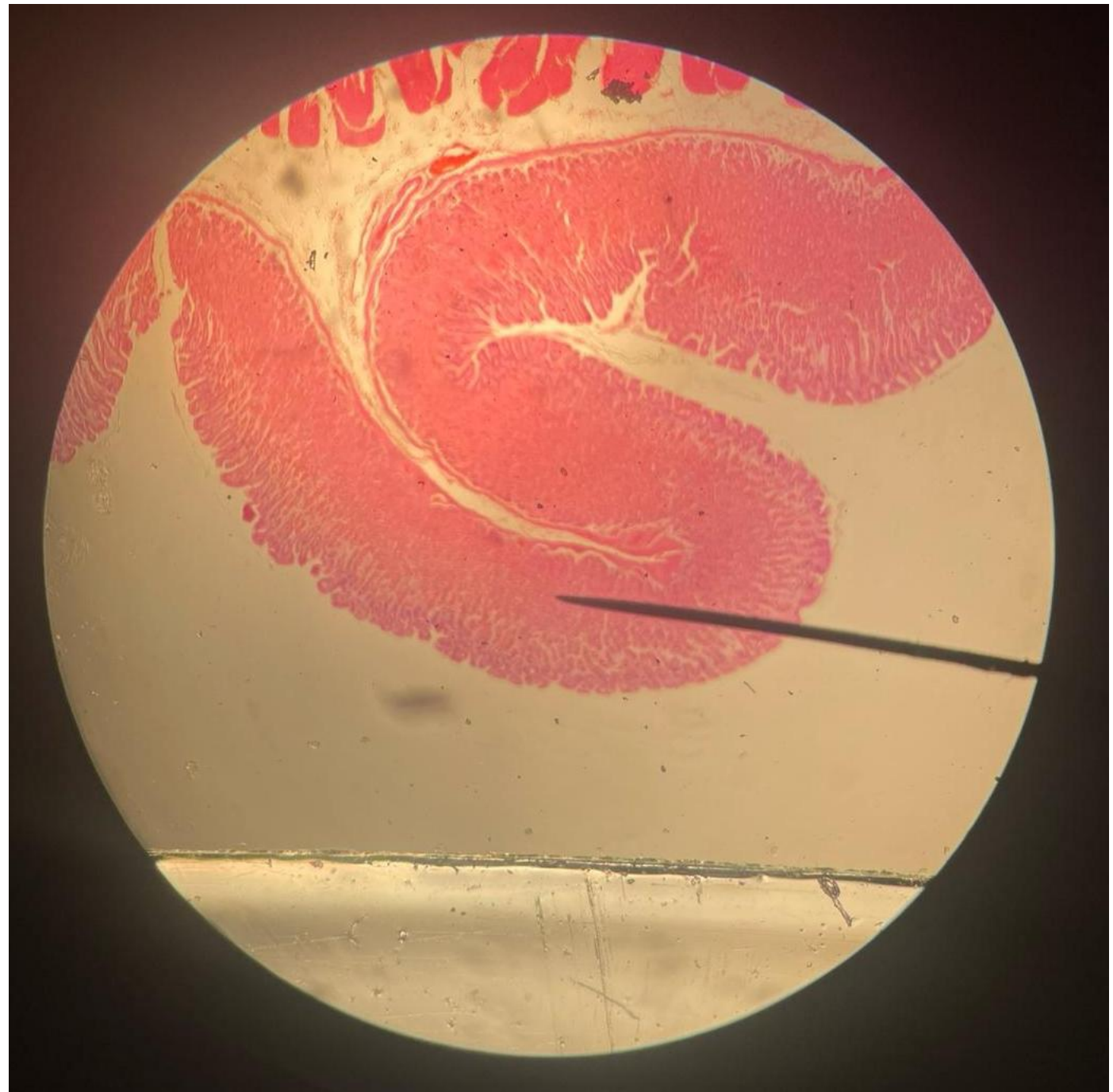

Sections of the Stomach



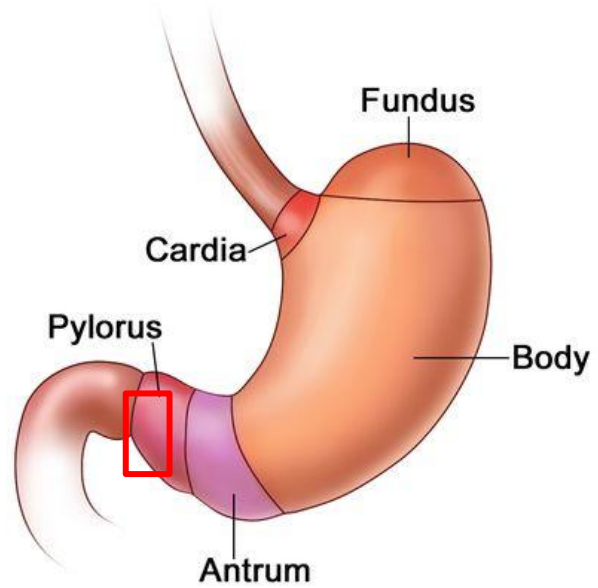

© 2018 Terese Winslow LLC
U.S. Govt. has certain rights

Stomach - Pylorus



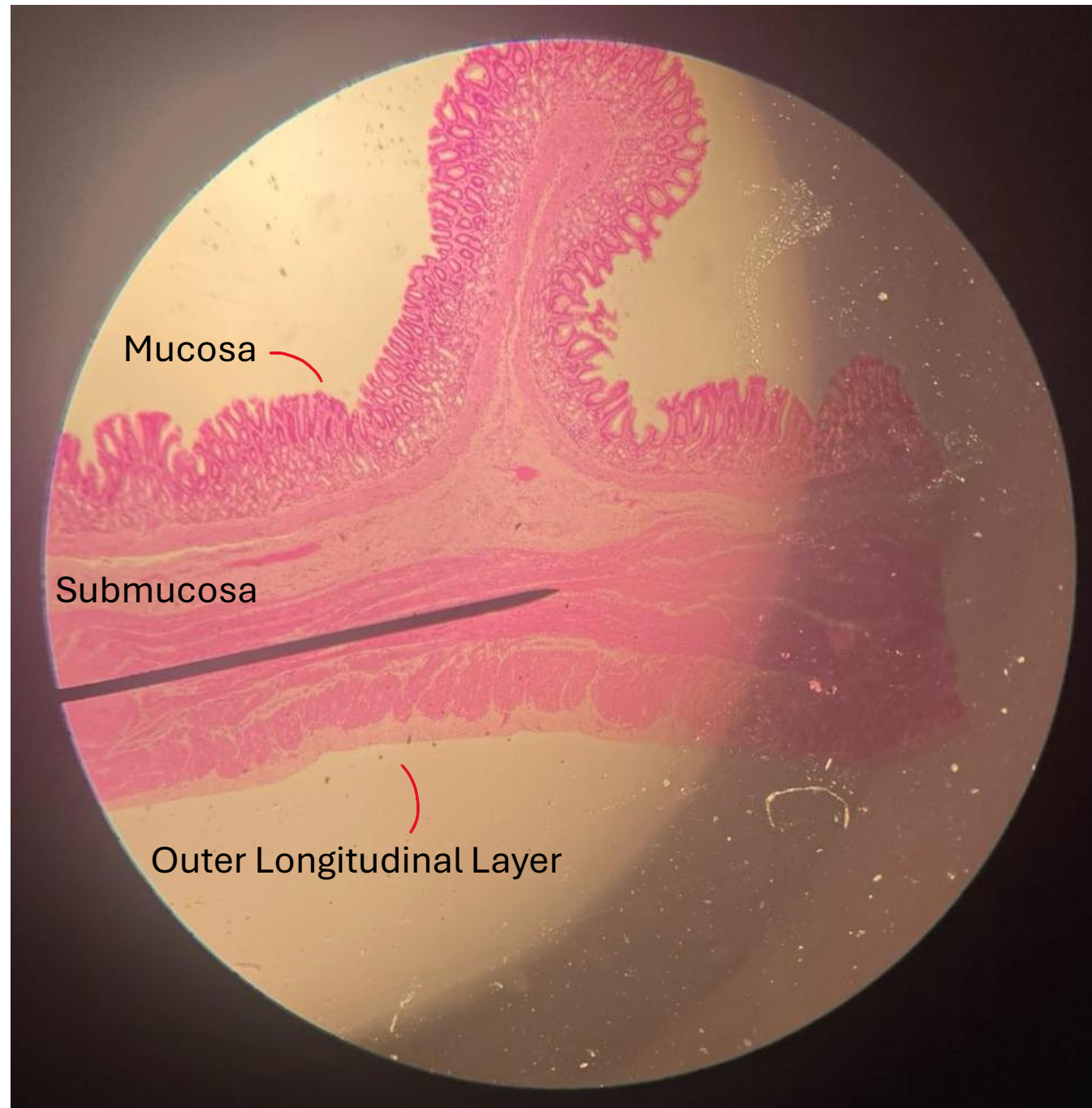

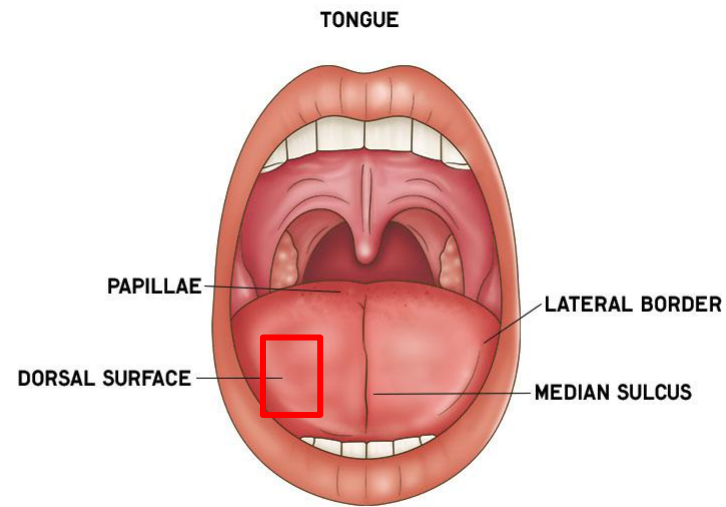

© Copyright 2021 Health Books UK Ltd.
www.anatomystuff.co.uk

AnatomyStuff

Tongue – Dorsal Surface





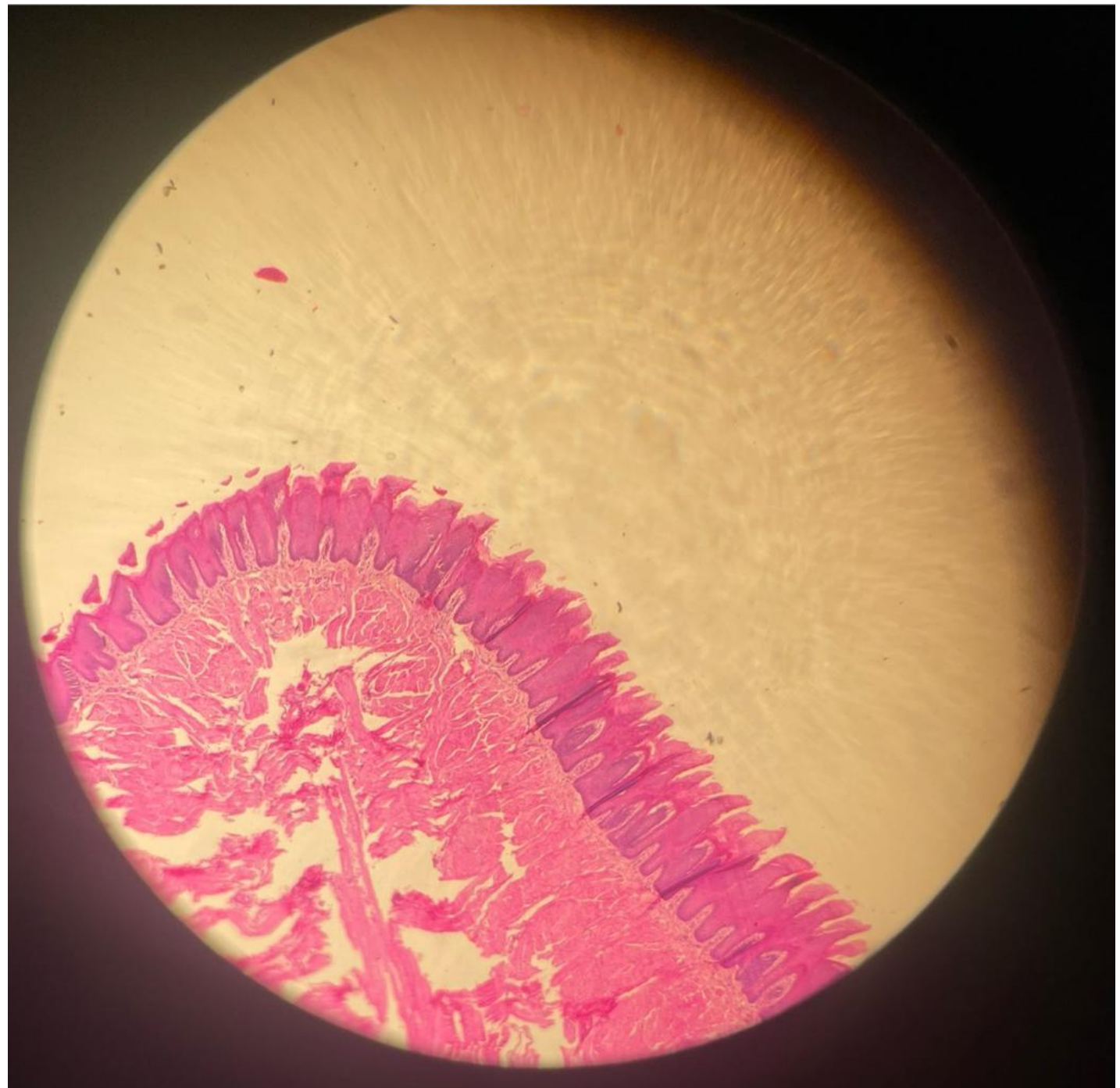

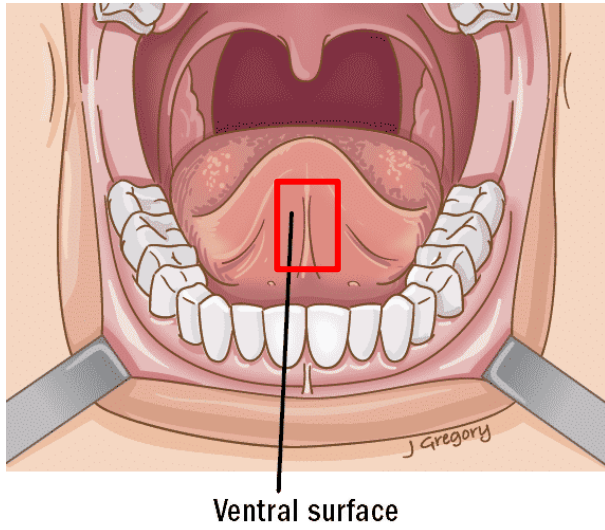

Tongue – Ventral Surface

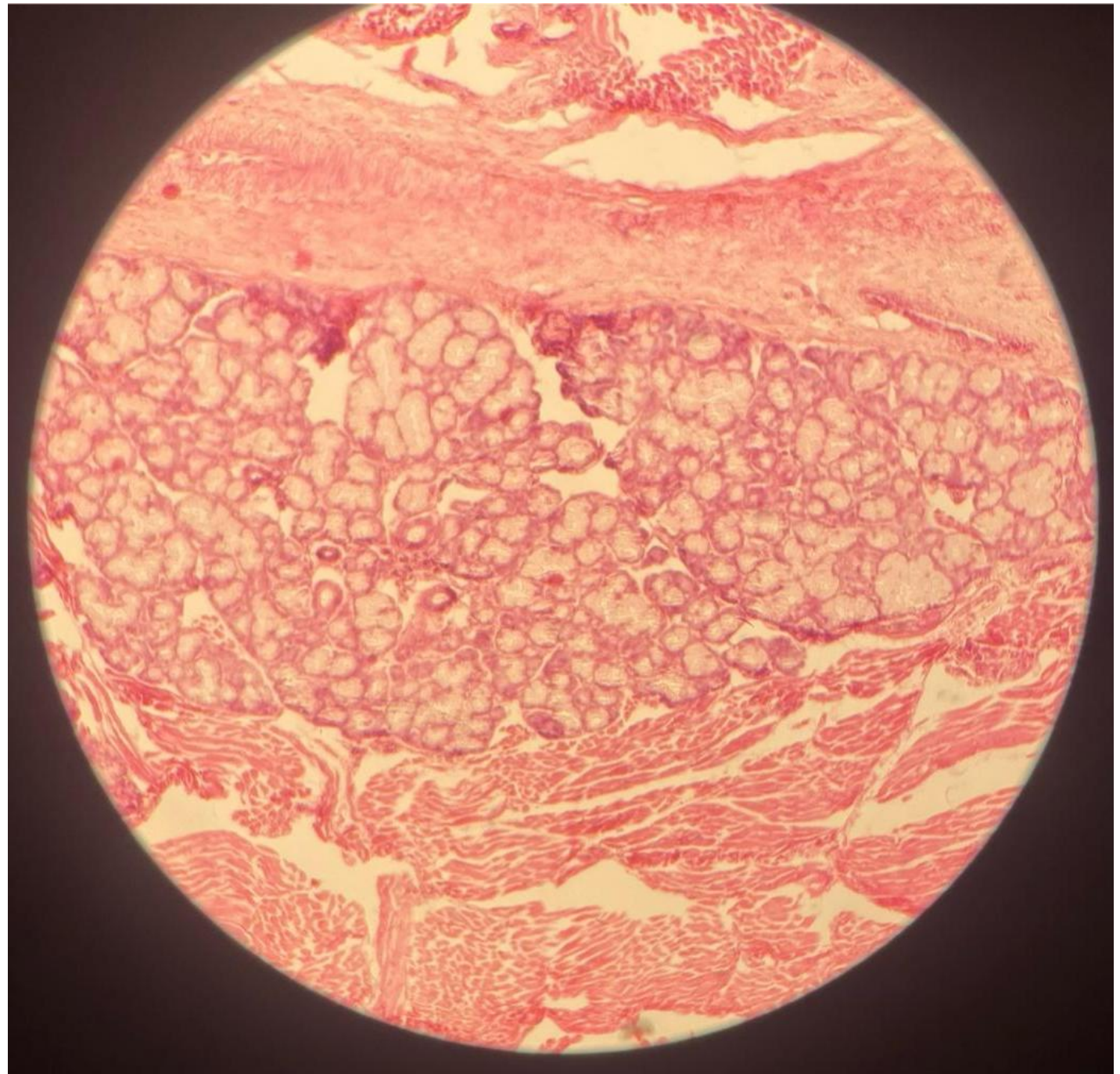

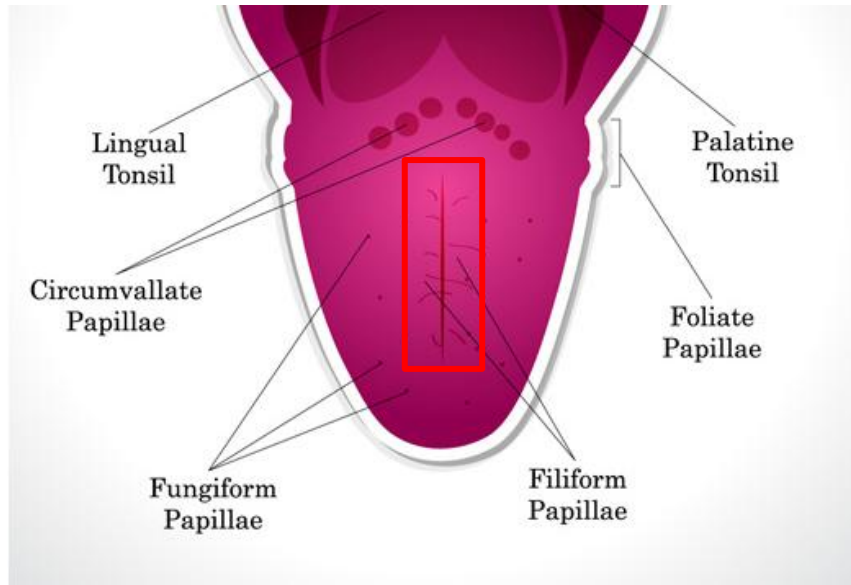

Tongue - Filiform Papillae

(anterior 2/3)



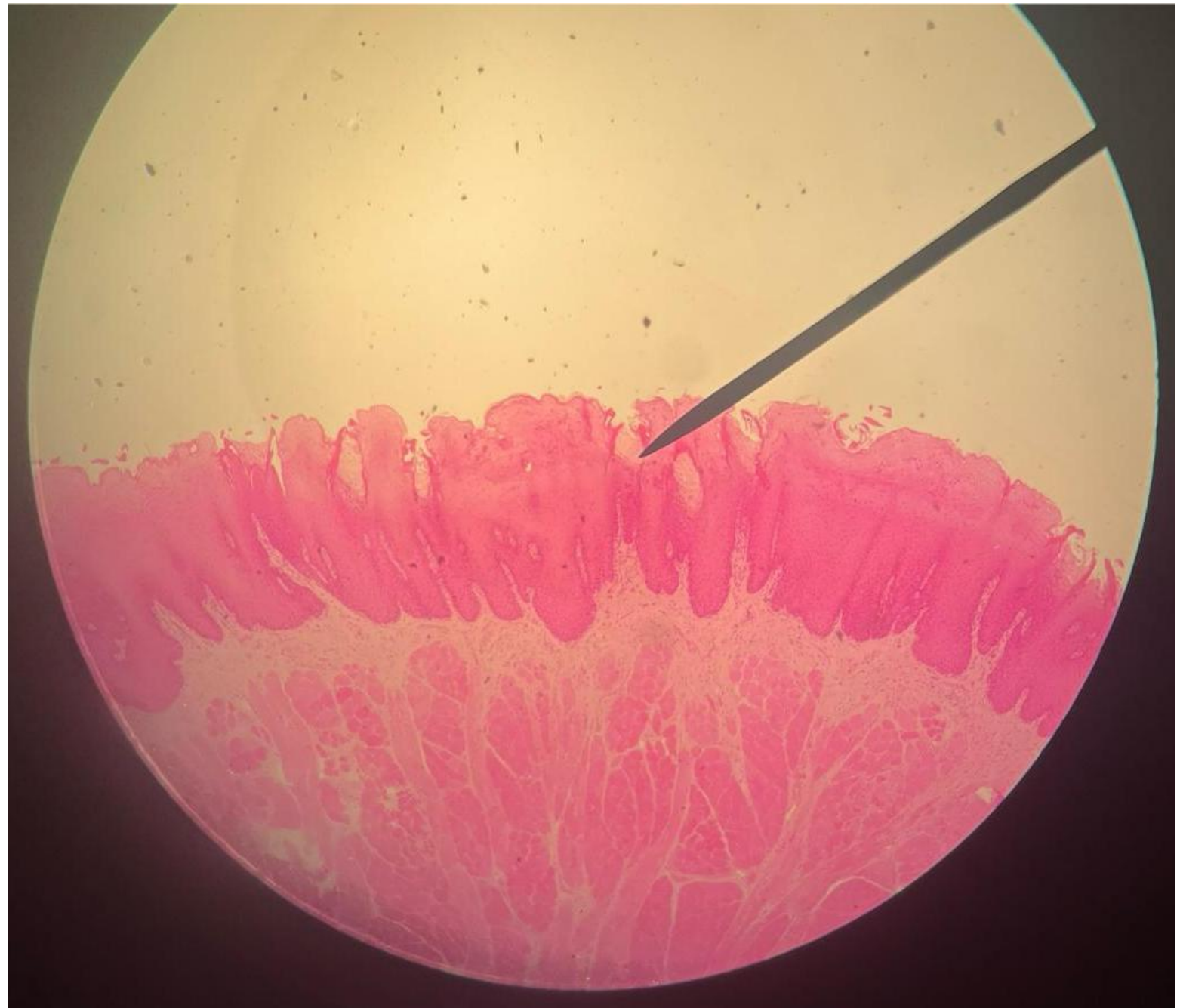

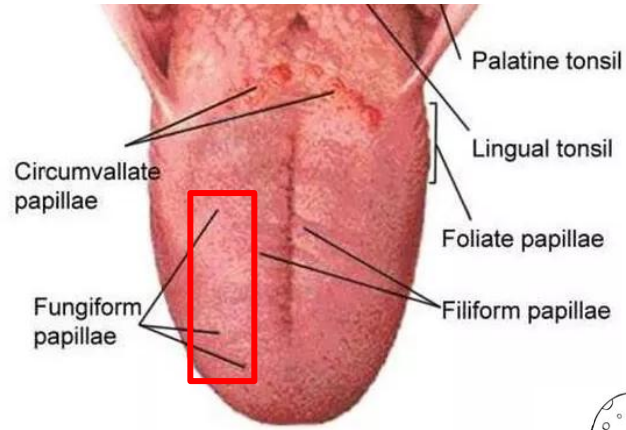

Tongue – Fungiform Papillae

(near the tip and sides of the tongue)

Sweet, Salty flavors

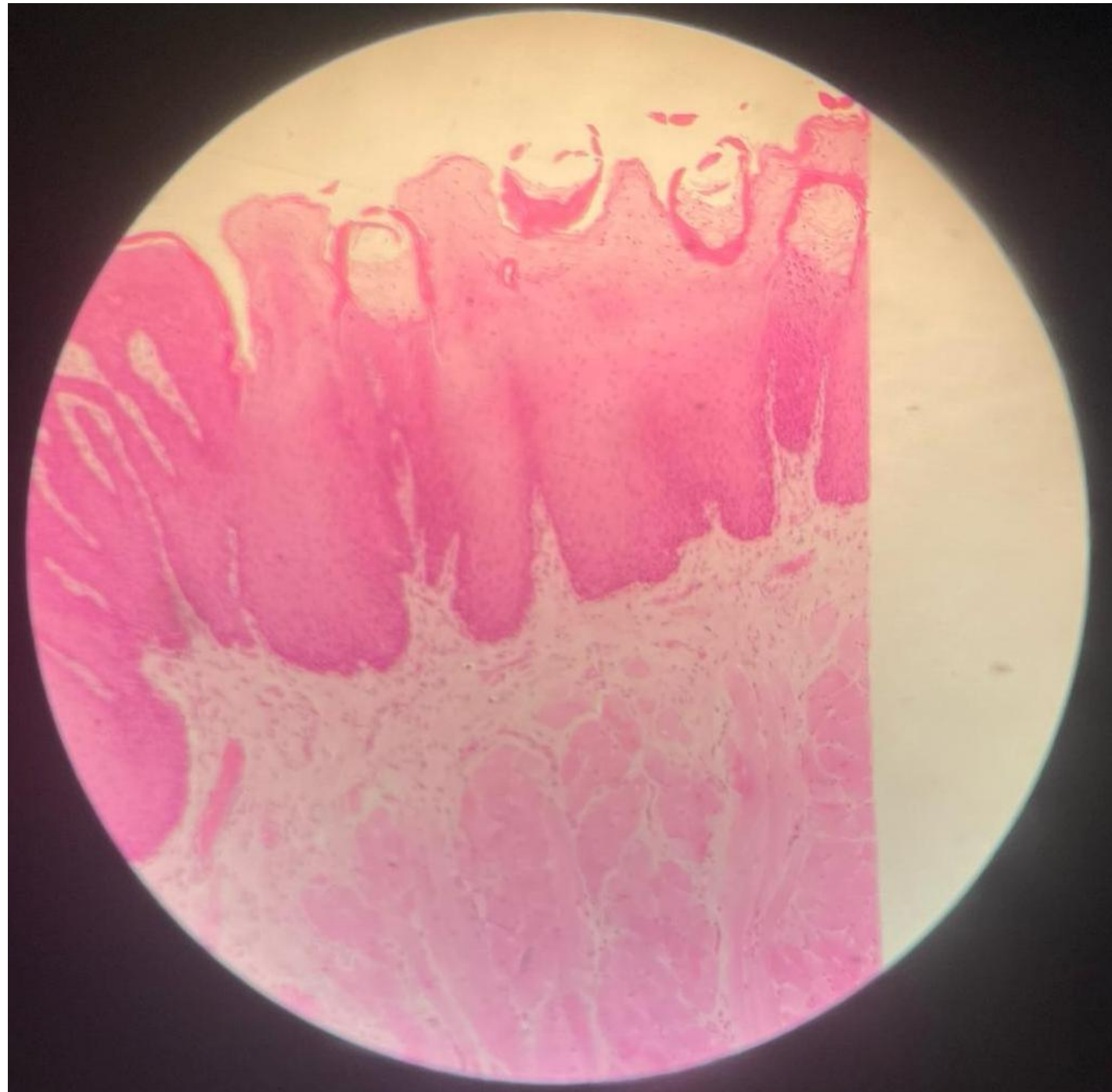

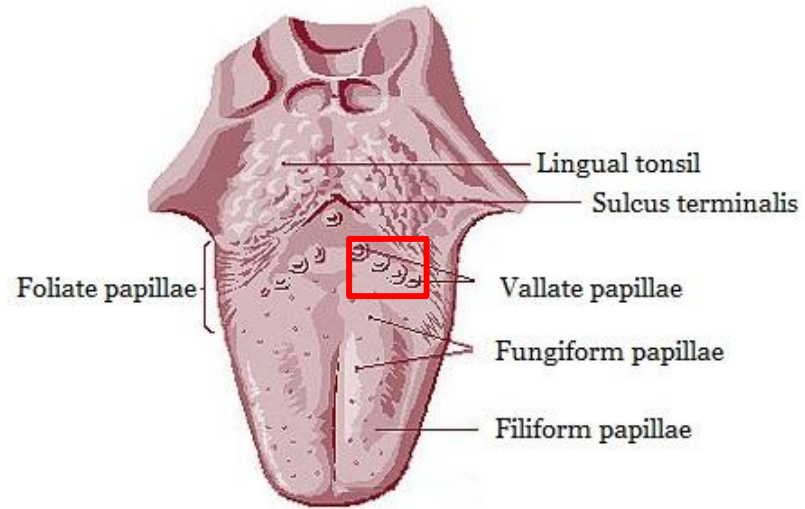

Tongue – Circumvallate Papillae

(between anterior 2/3 and posterior 1/3)

Responsible for **bitter** flavors





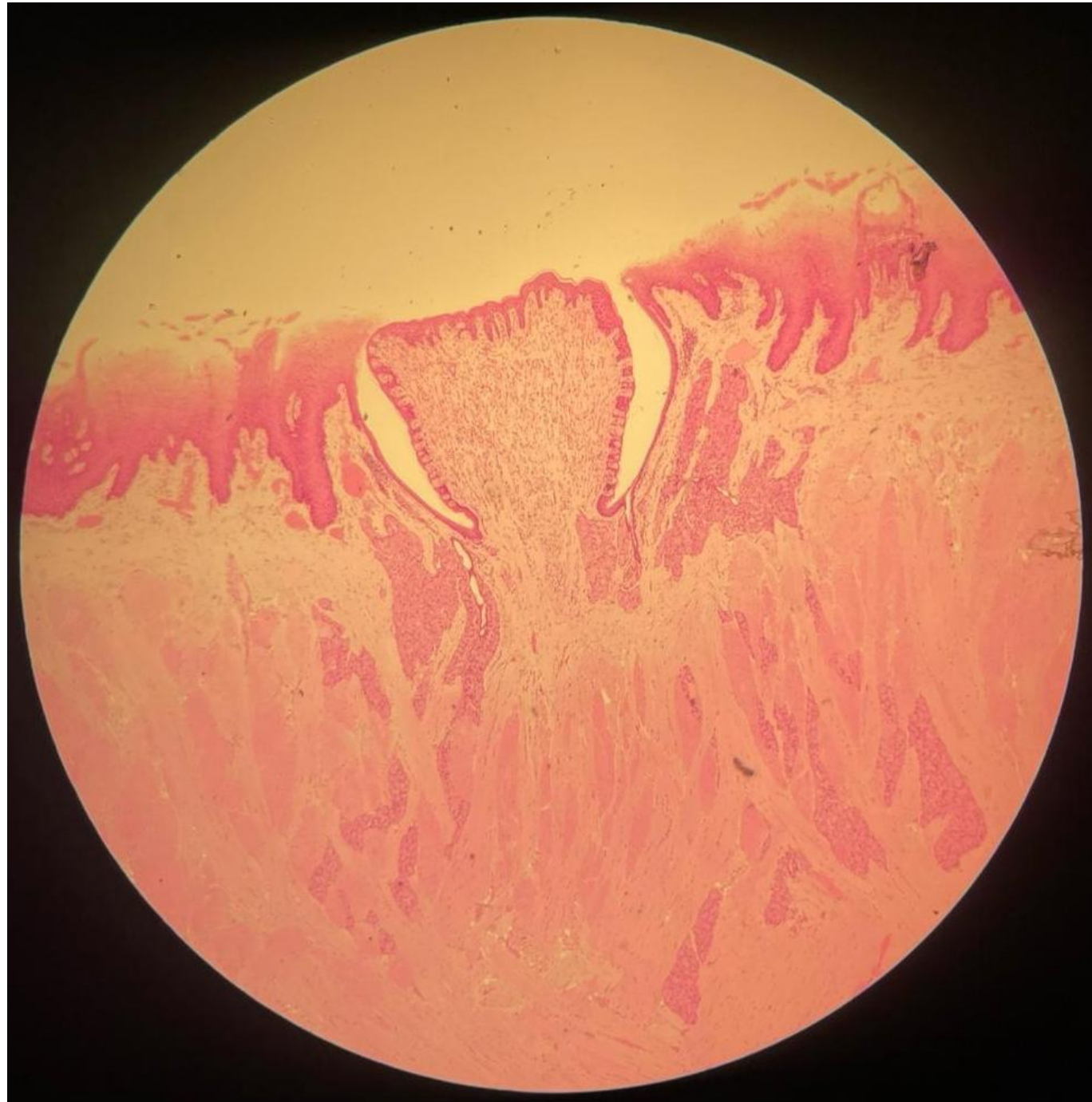

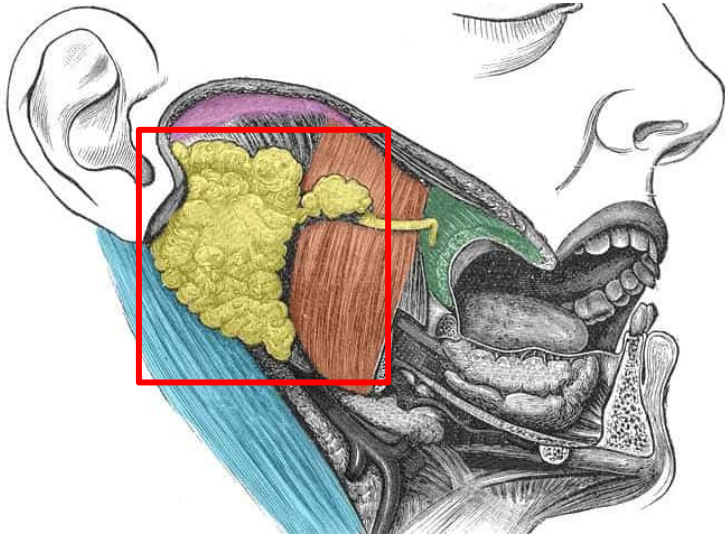

Parotid Gland
(Serous secretion)

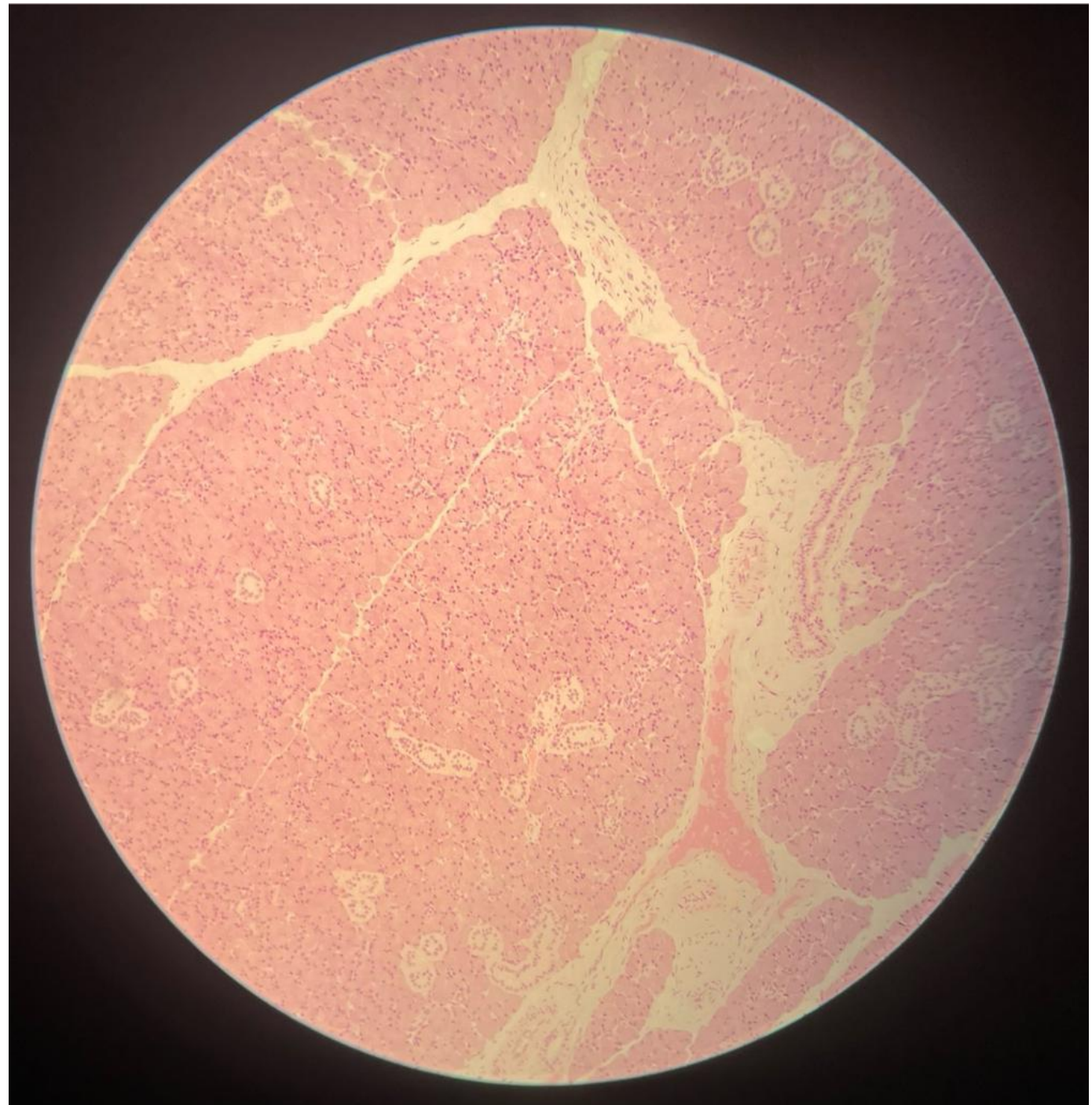

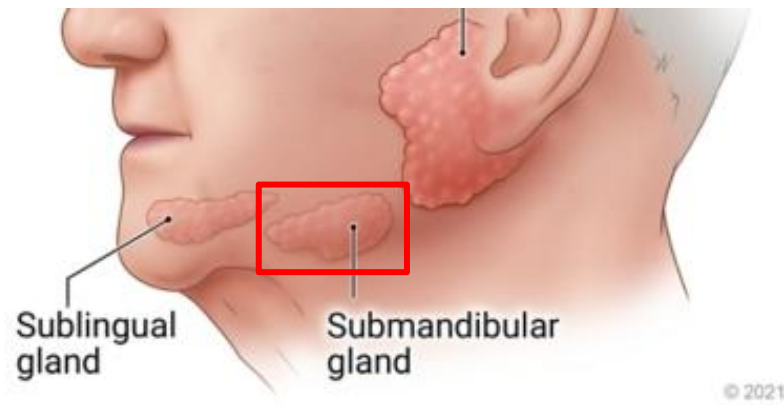

Submandibular Gland

(Mixed secretion – mainly serous)

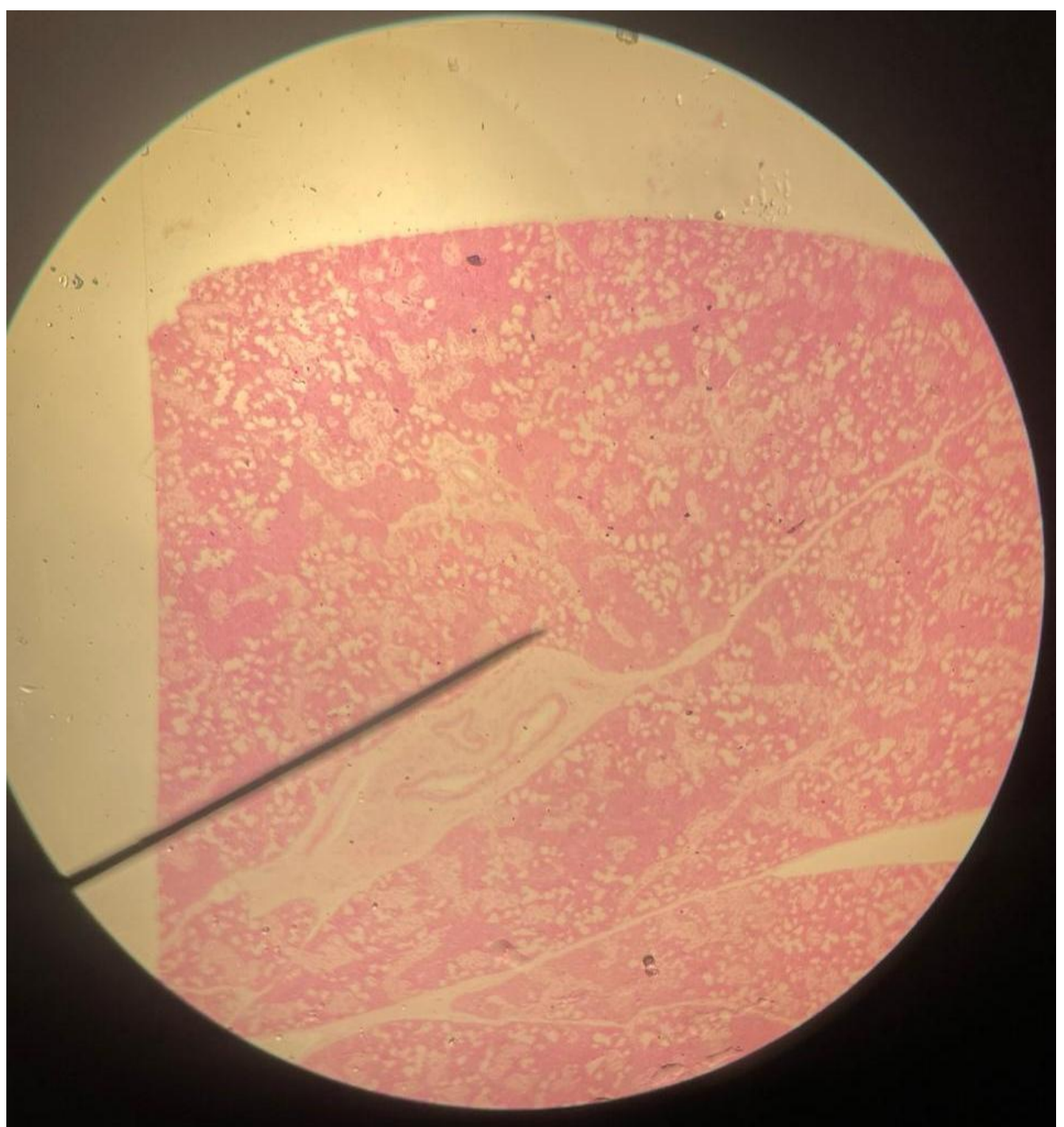

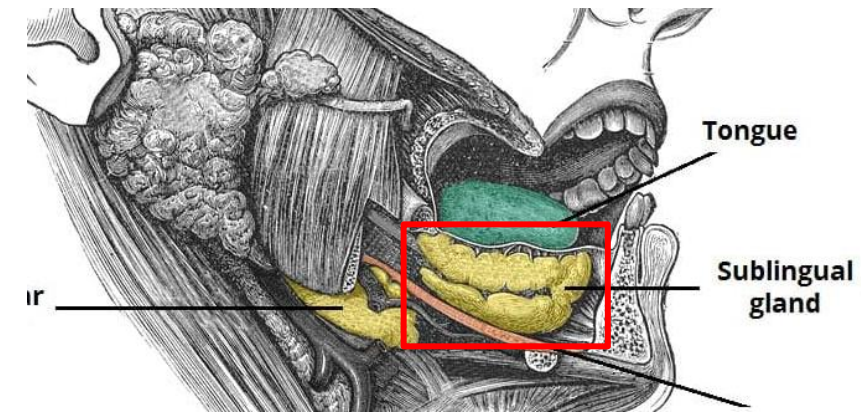

Sublingual Gland

(Mixed secretion – mainly mucous)





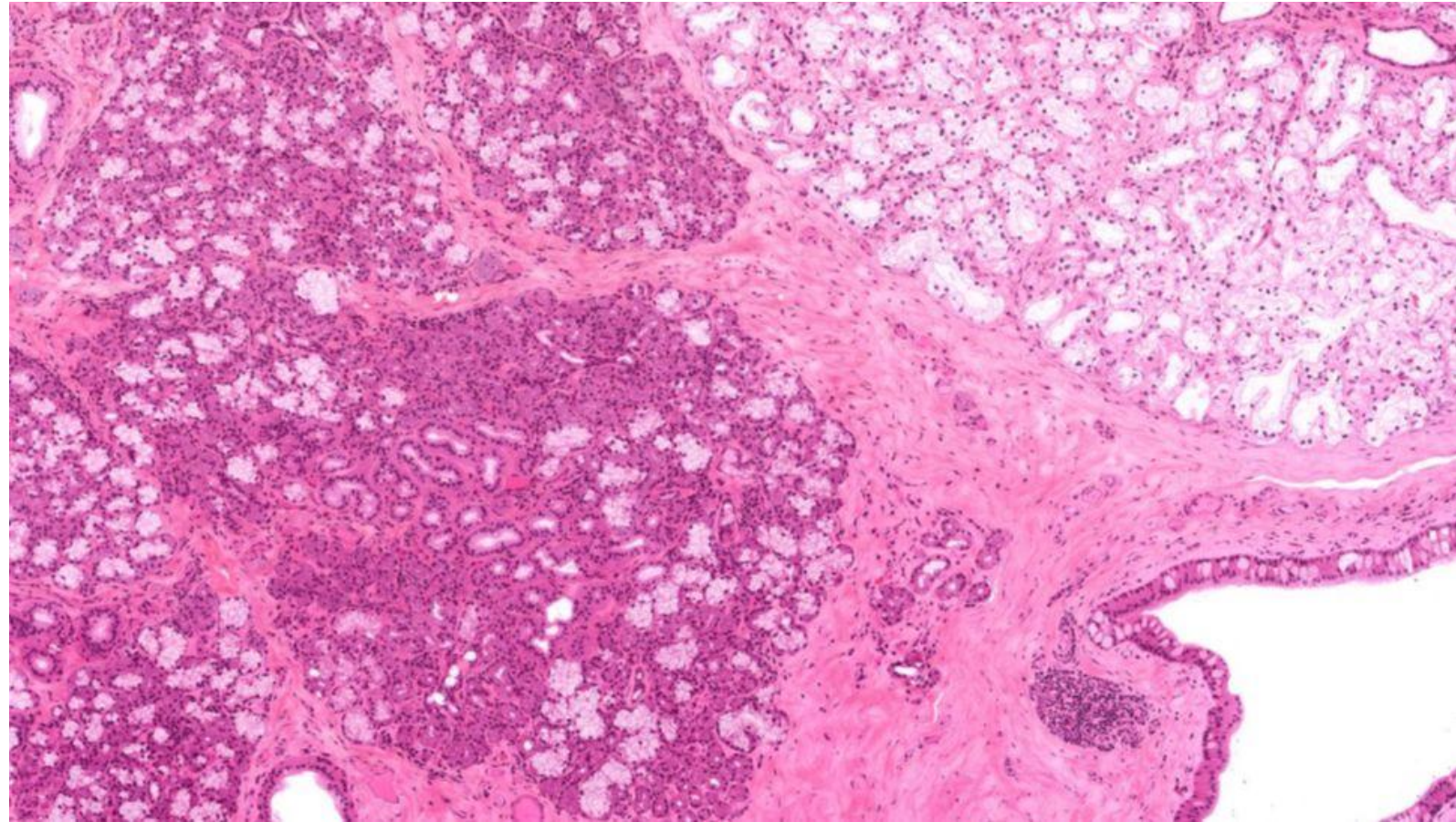

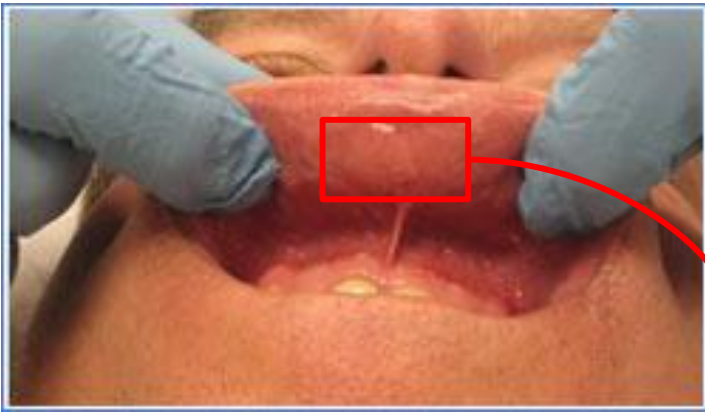

Lip – Inside
(oral mucosa)



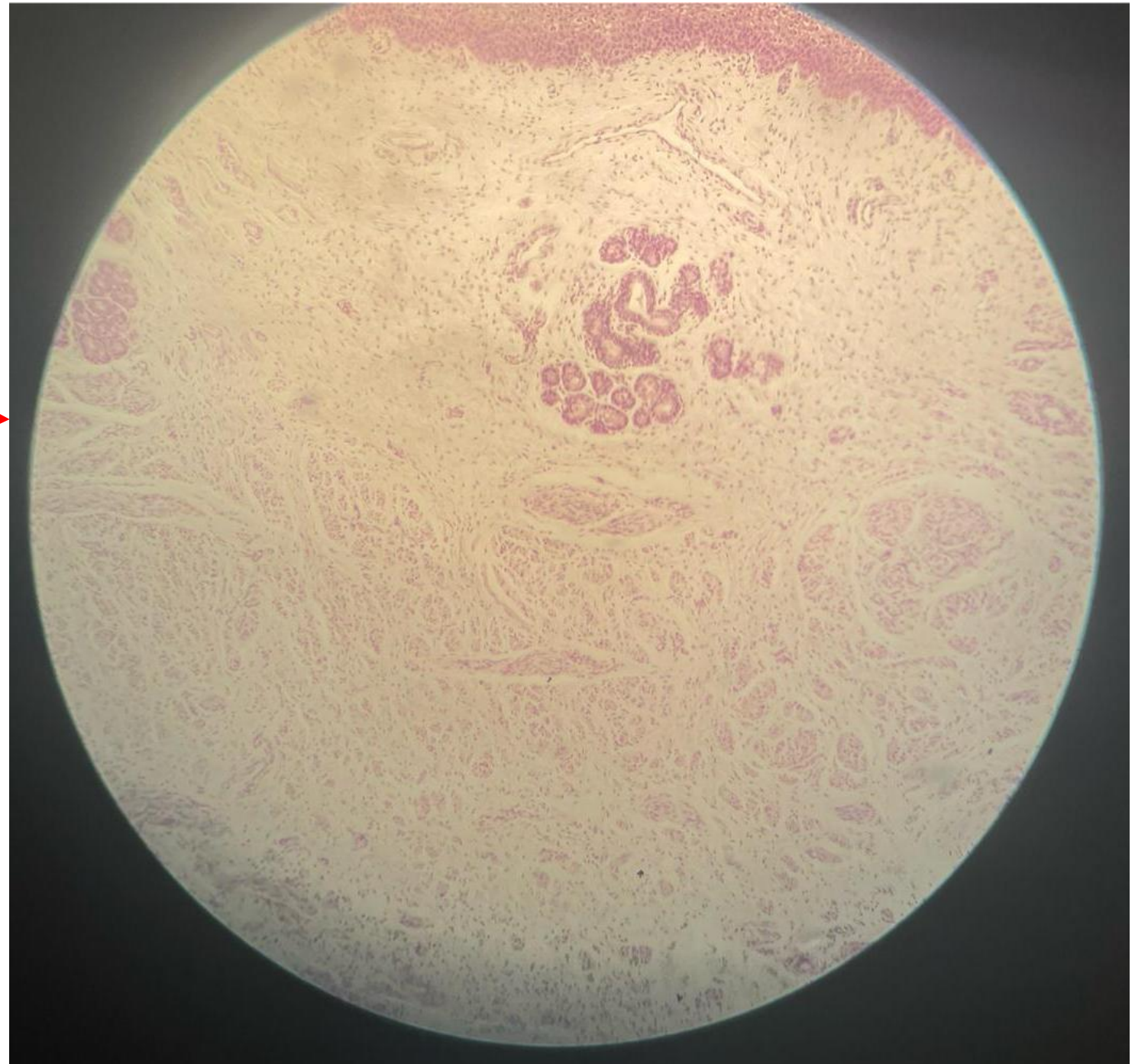

Still want a better view? Check this website 😊

- Histology Guide – virtual microscopy laboratory:

<https://histologyguide.com/slidebox/slidebox.html#organs>