

Practical Physiology

Normal



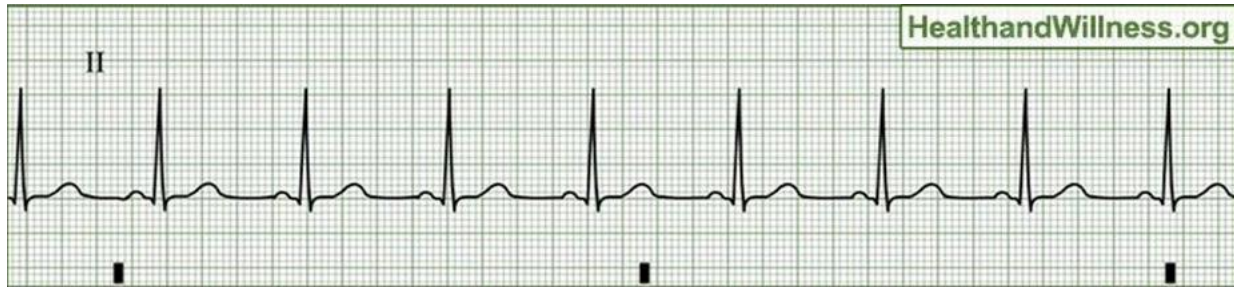

P wave:

LA enlargement

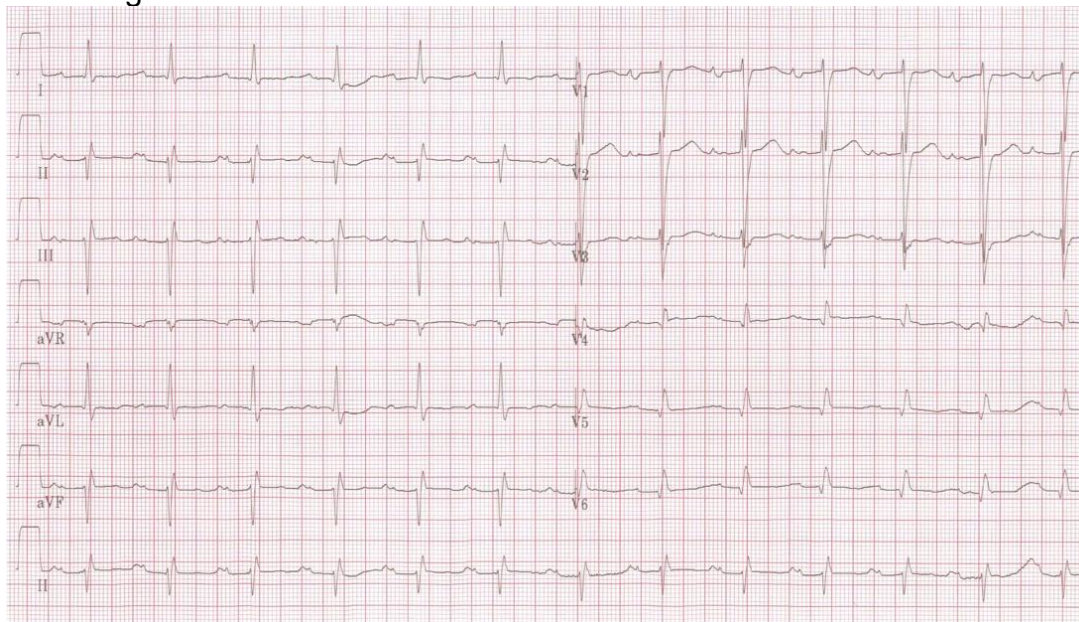

P-R interval:

1st degree AV block



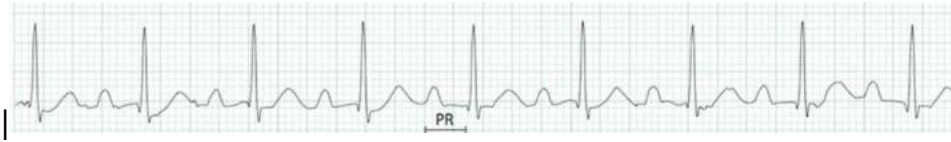

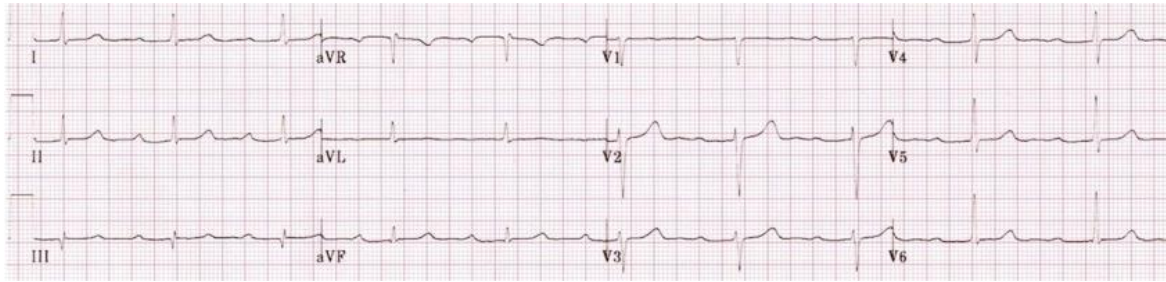

Mobitz II



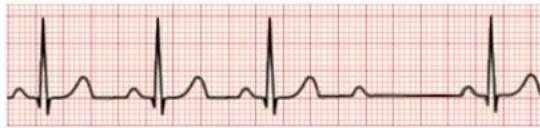

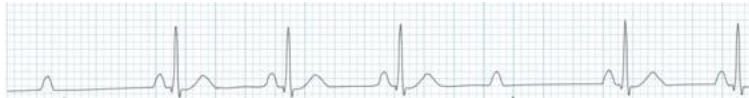

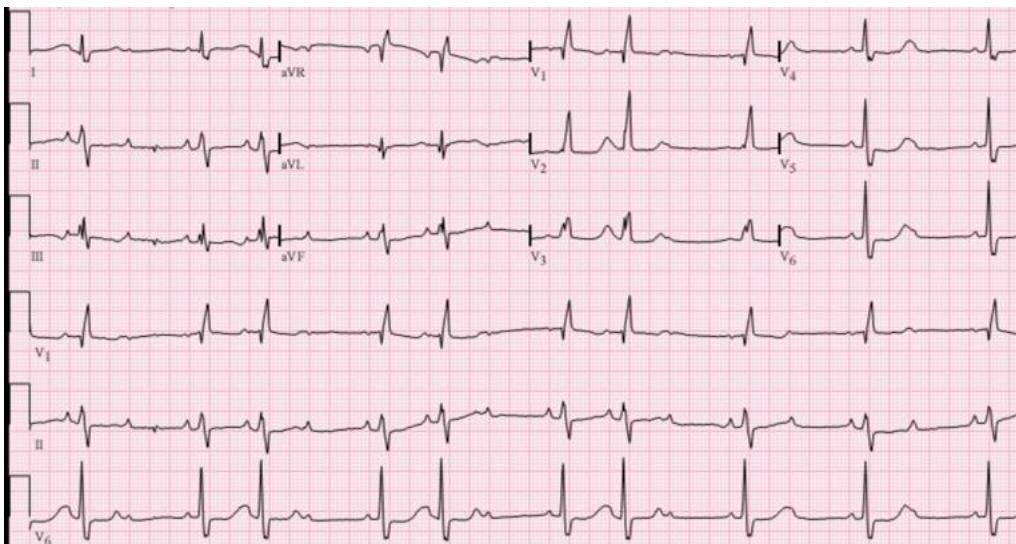

Mobitz I

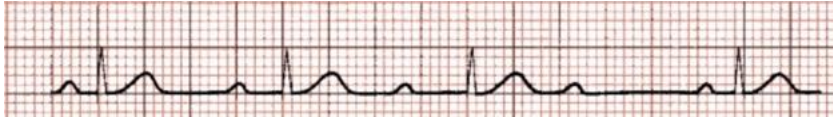

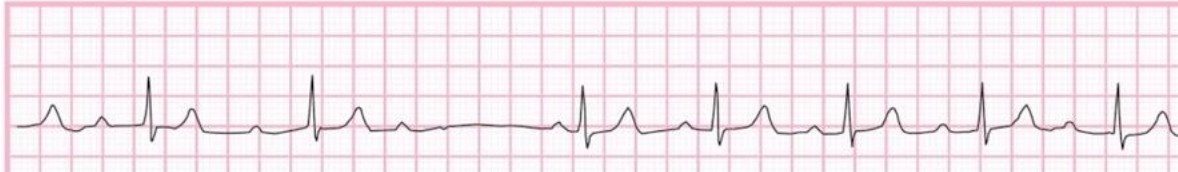

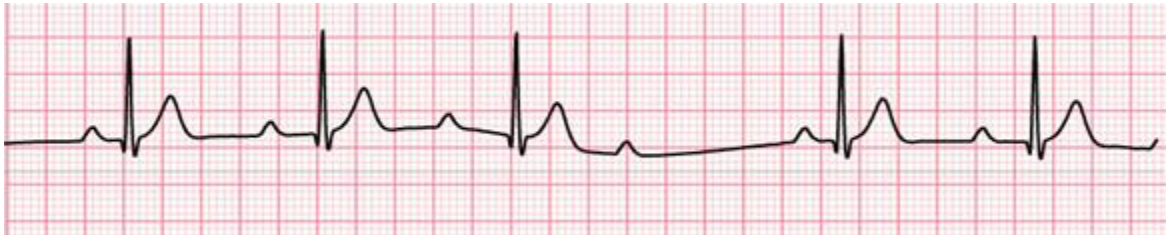

3rd degree

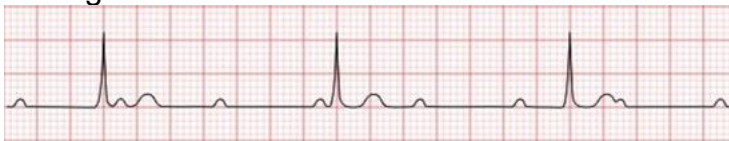

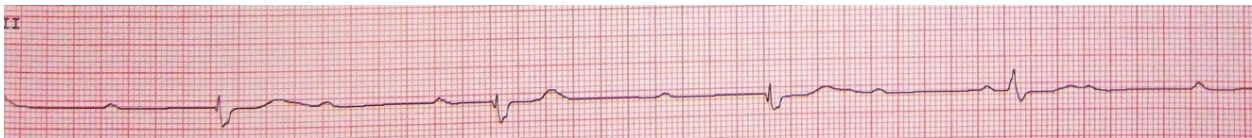

QRS complex:

High voltage



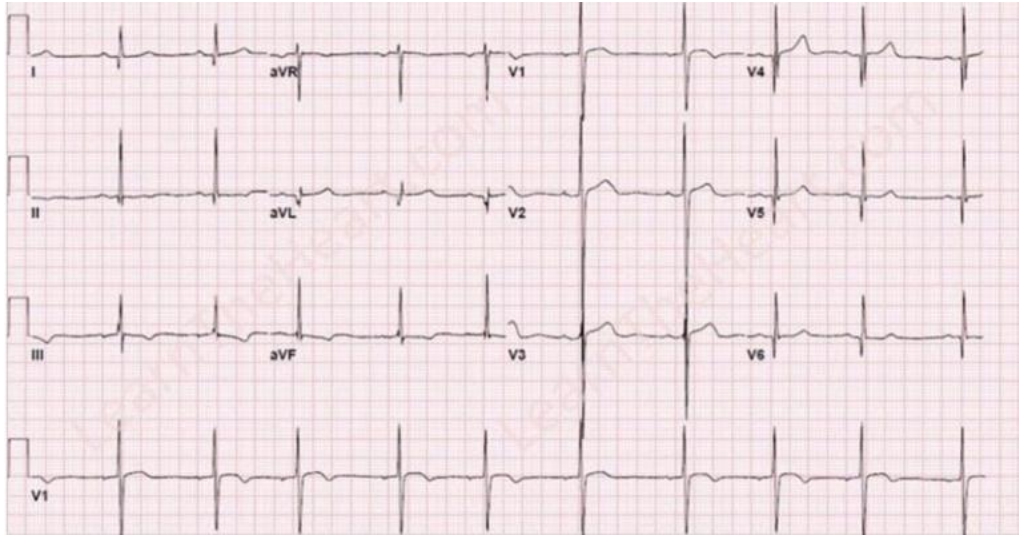

Low voltage



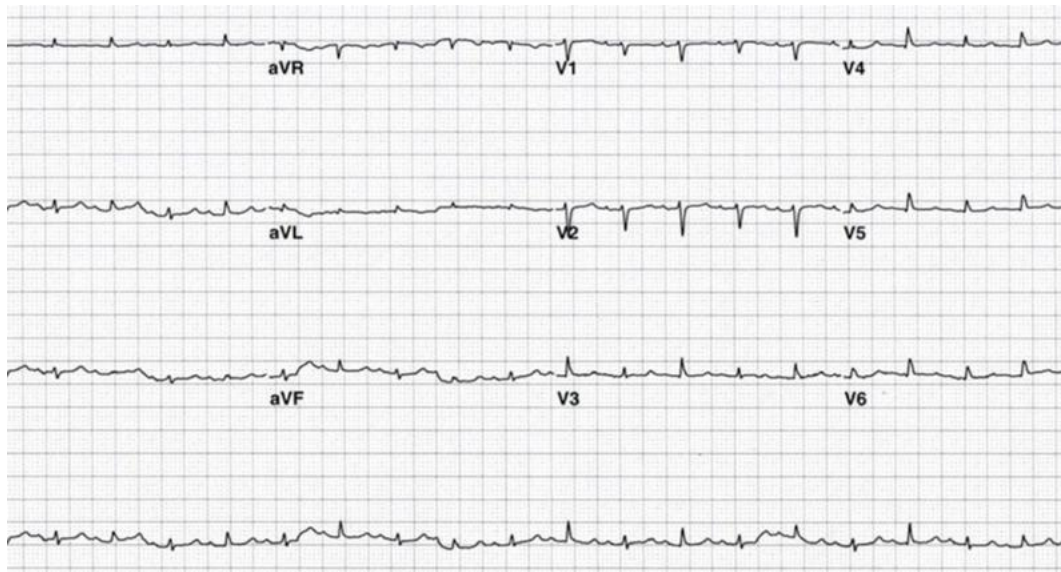

Wide
LBBB



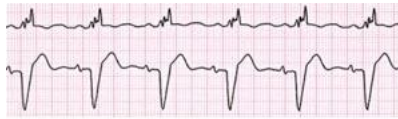

RBBB



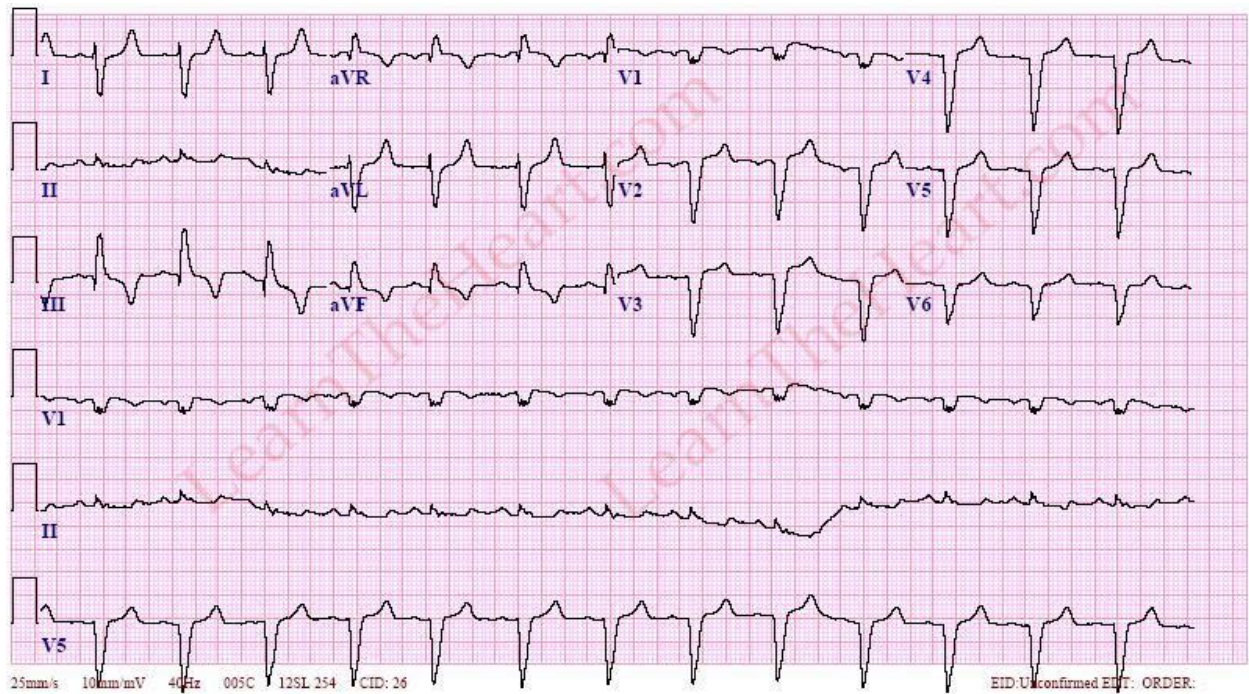

ST segment:

STEMI

Anteroseptal

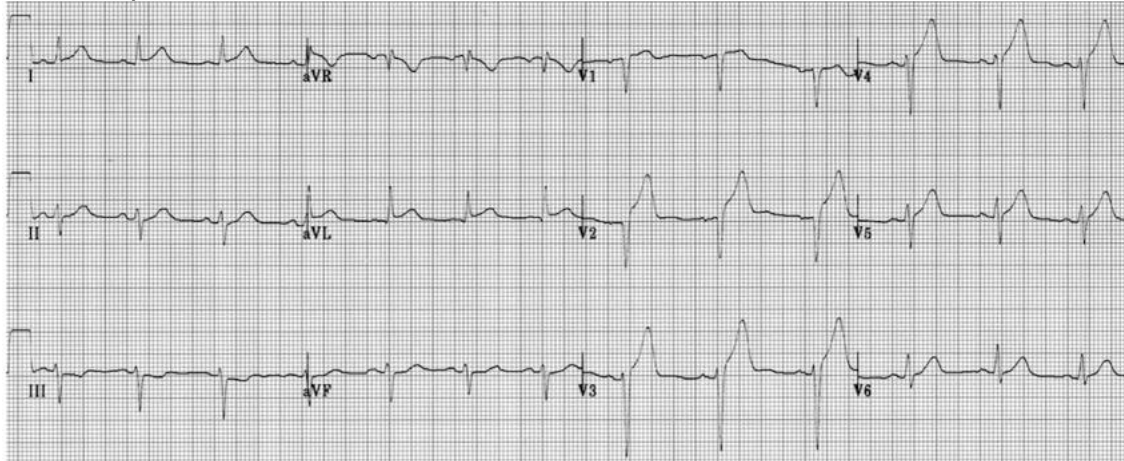

Lateral

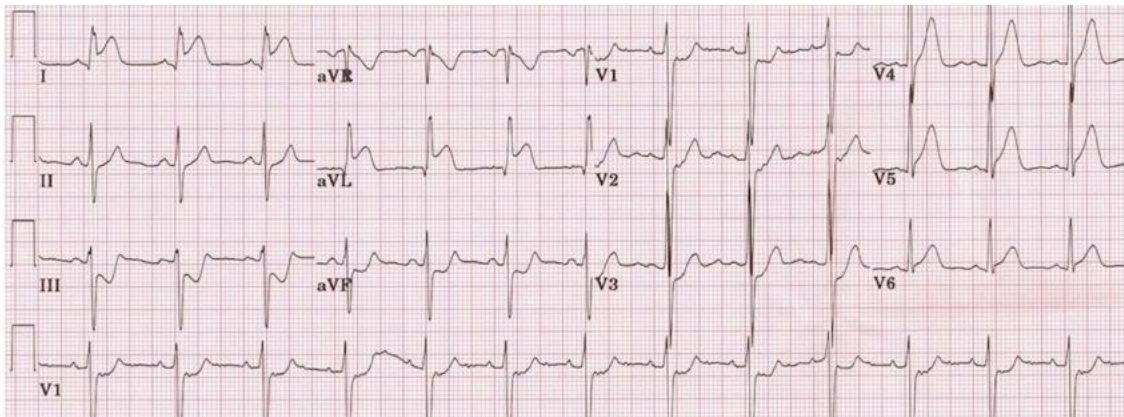

Inferior



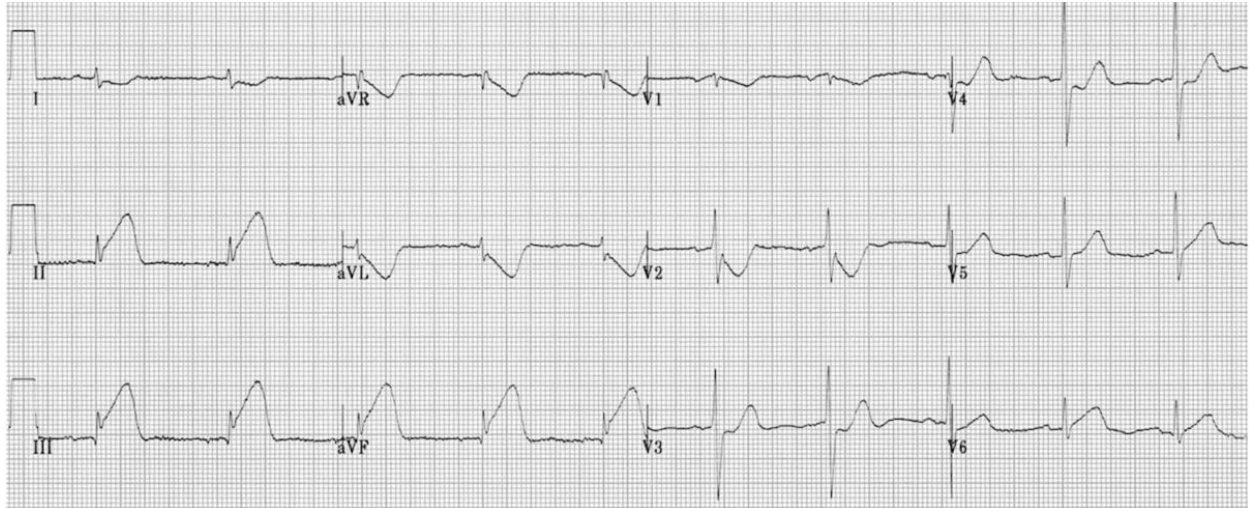

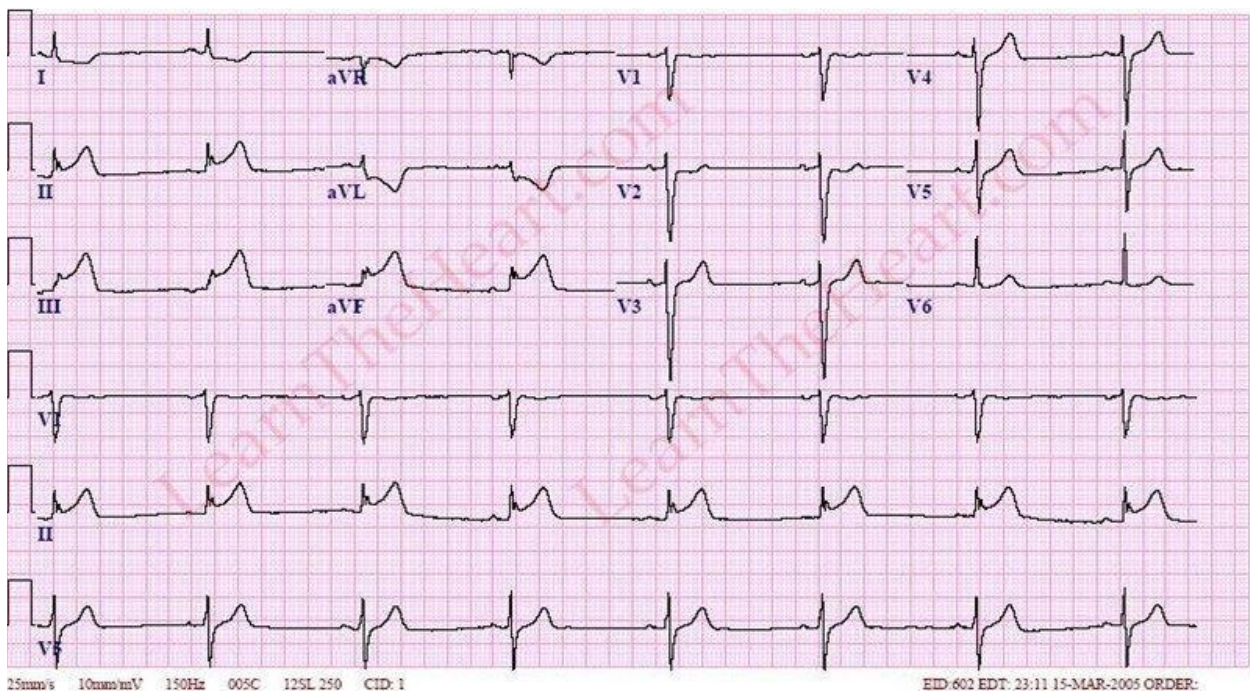

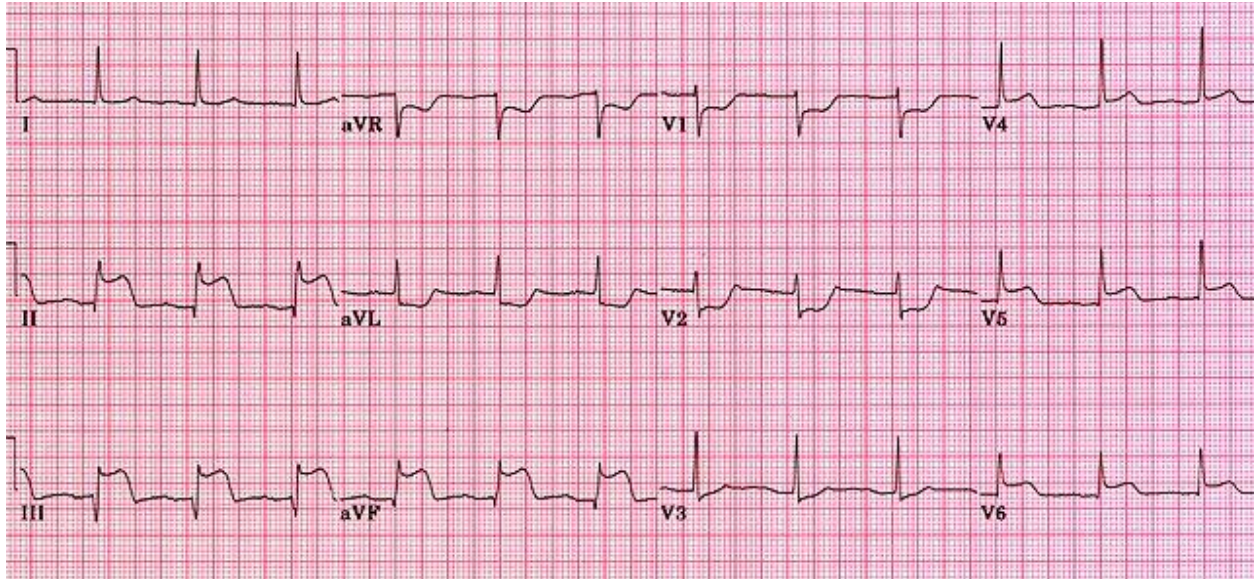

Anterolateral



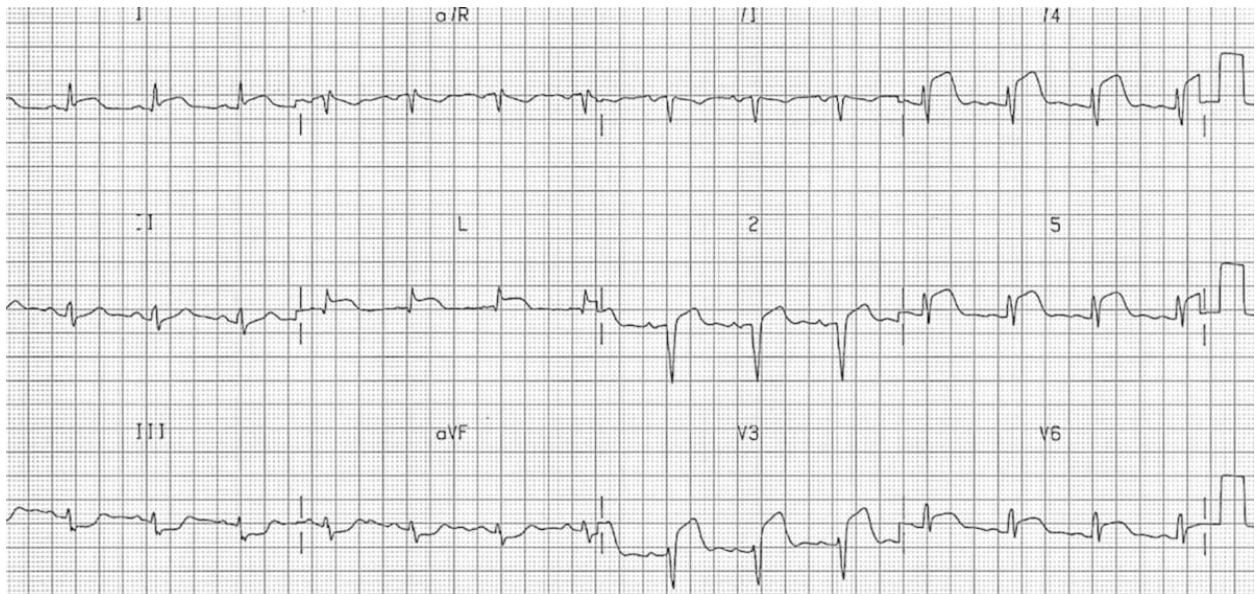

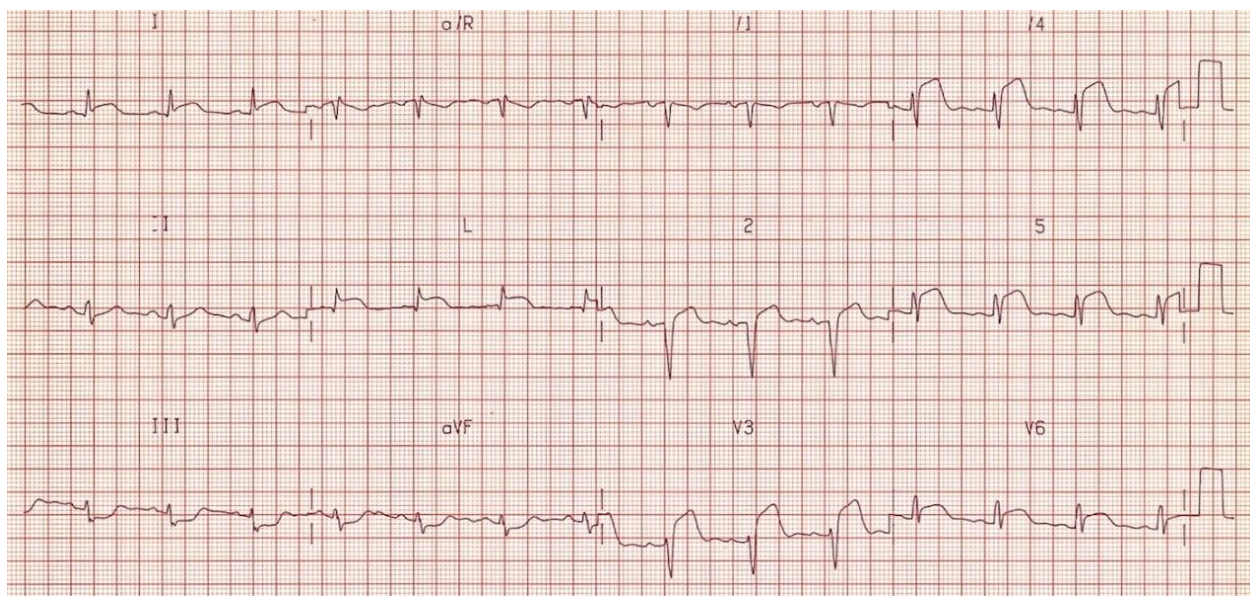

ST depression



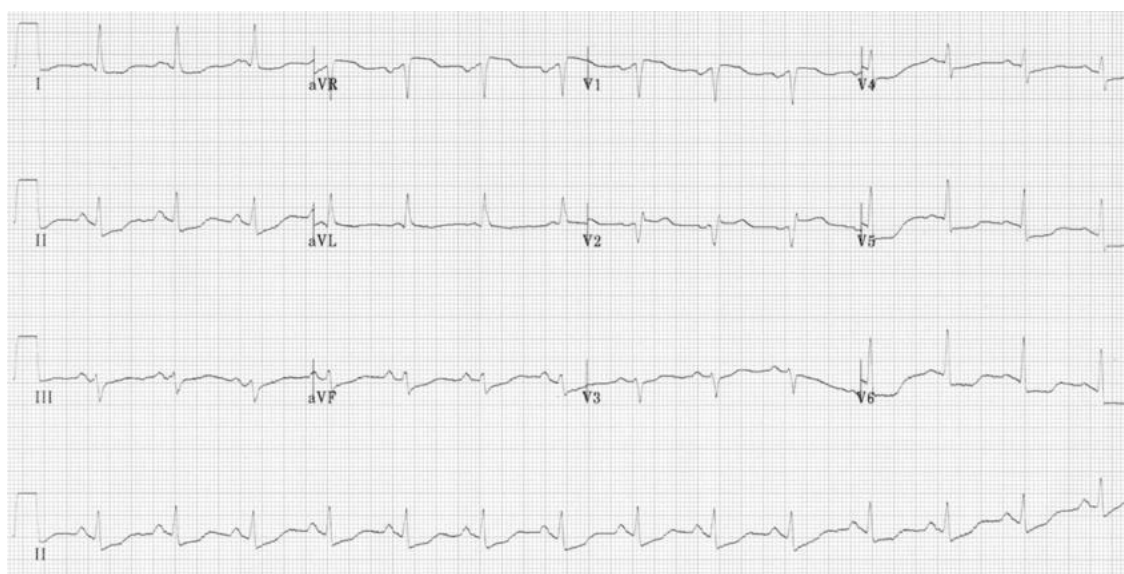

T wave:

T wave inversion post acute MI associated with prolonged QT interval



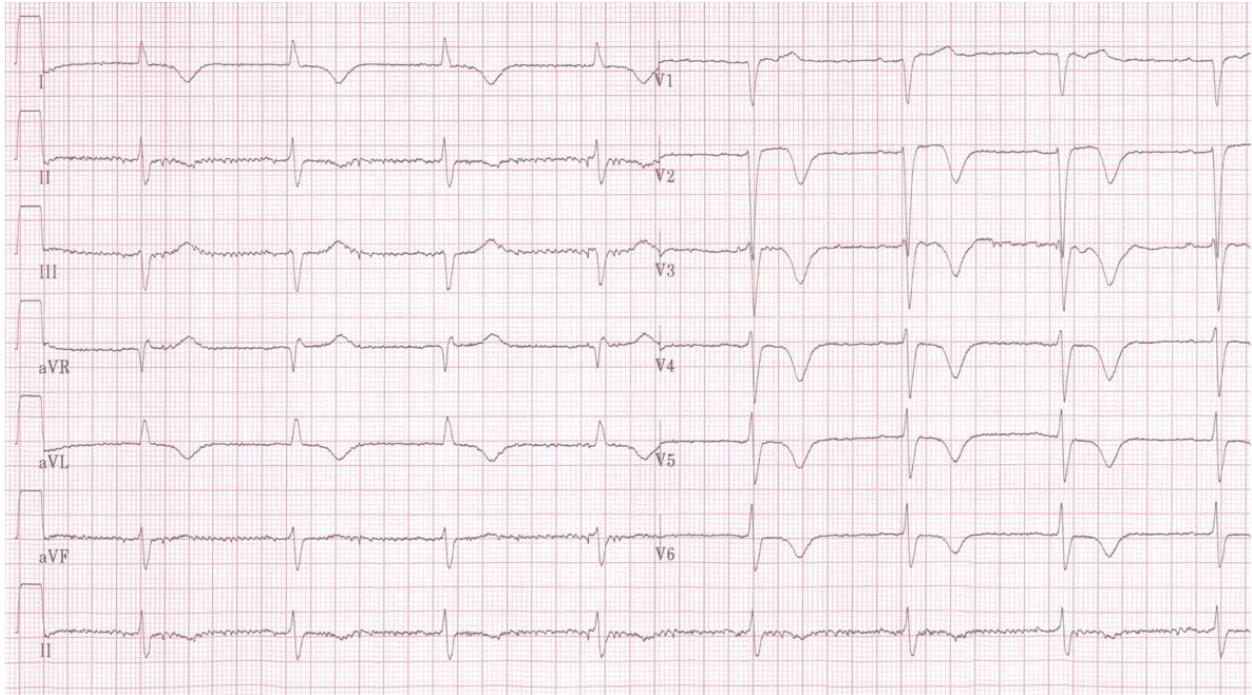

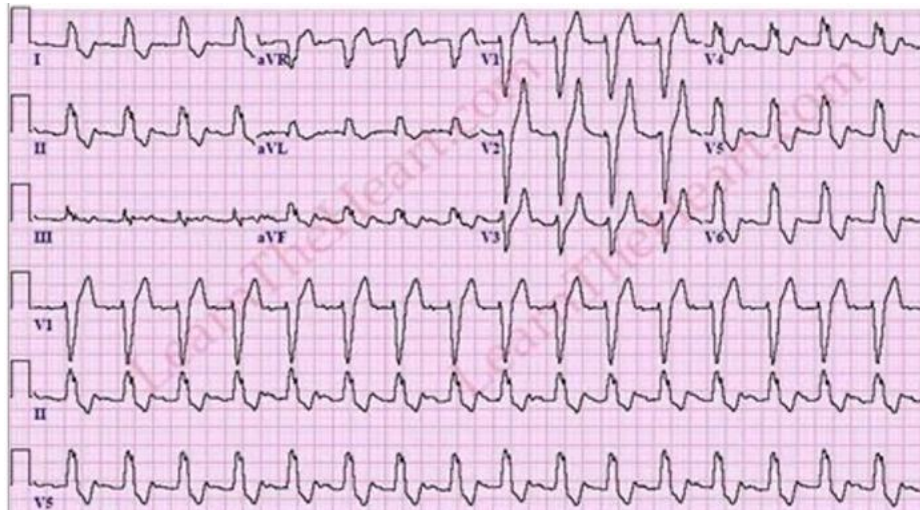

Q-T interval:

